sup. View of male Pelvic cavity

M. Gbreel

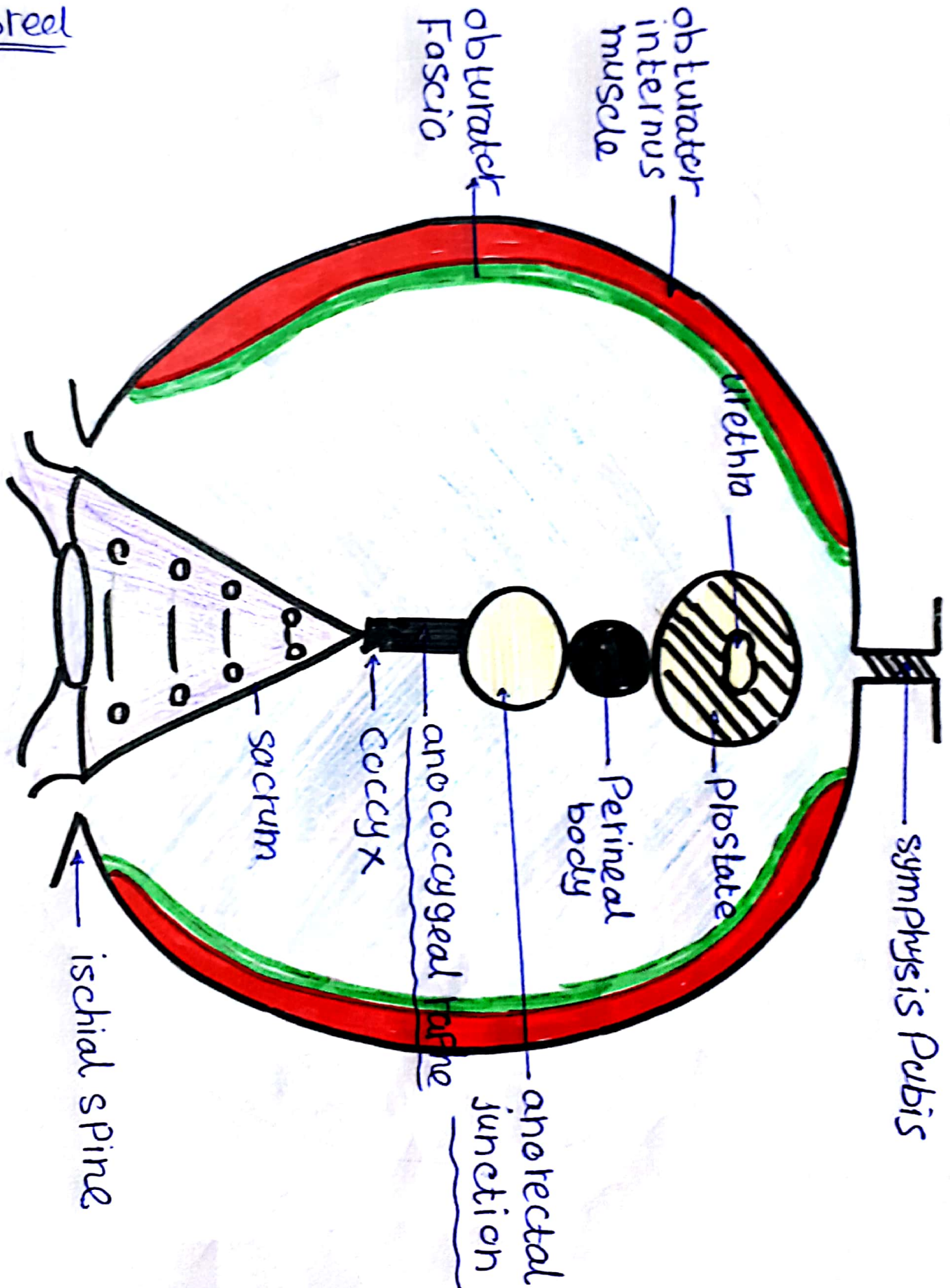

VISIT...

LANZAROTE
Caliente.COM

sup. view of Female Pelvic cavity

M. gbreel



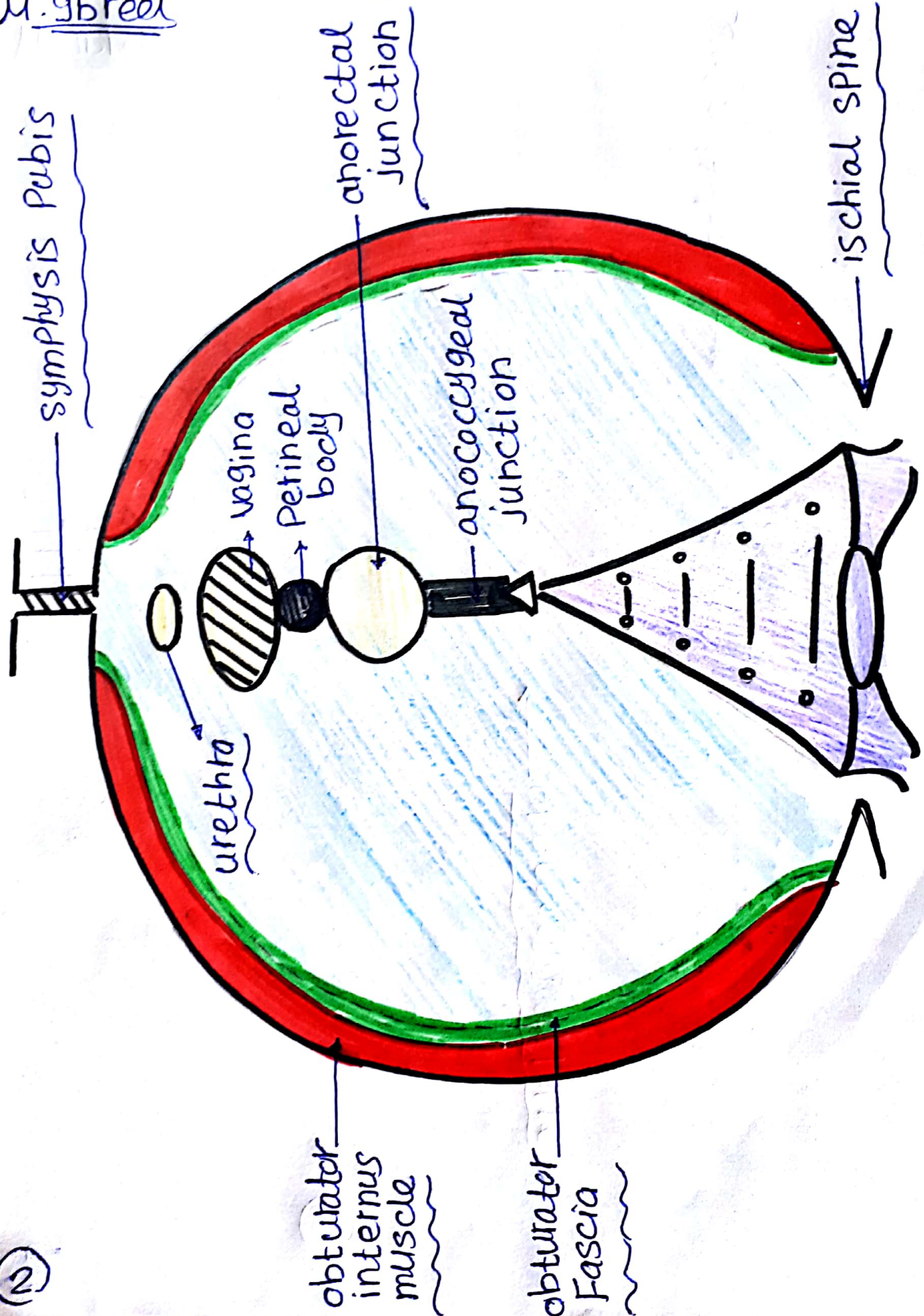

Divisions of Pelvis

M. gbreel

False Pelvis



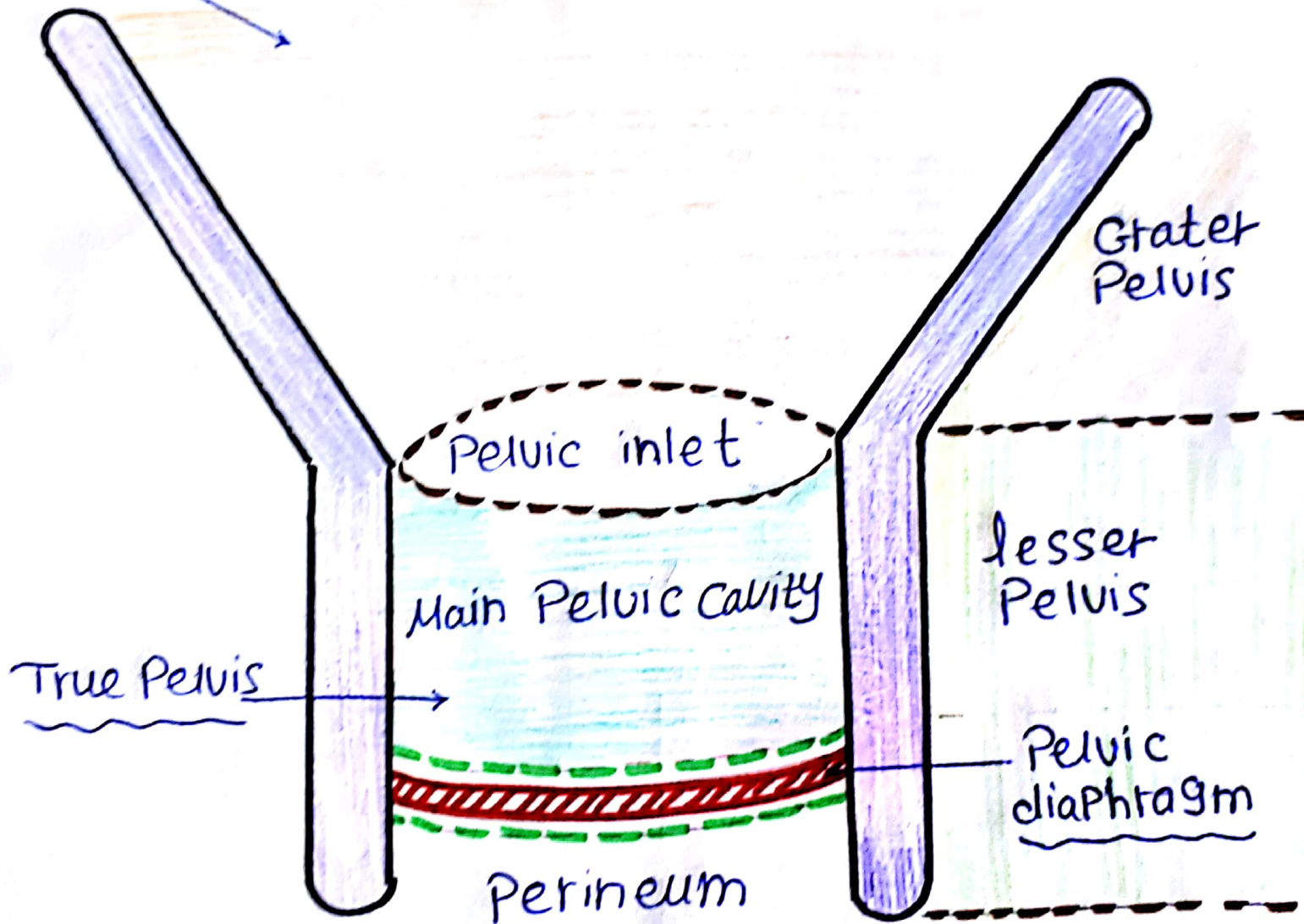

attachments of Piriforms and obturator internus

M. gbleel

- action of obturator internus: • lat. rotation
- Action of Piriform muscle: • lat. rotation & abduction



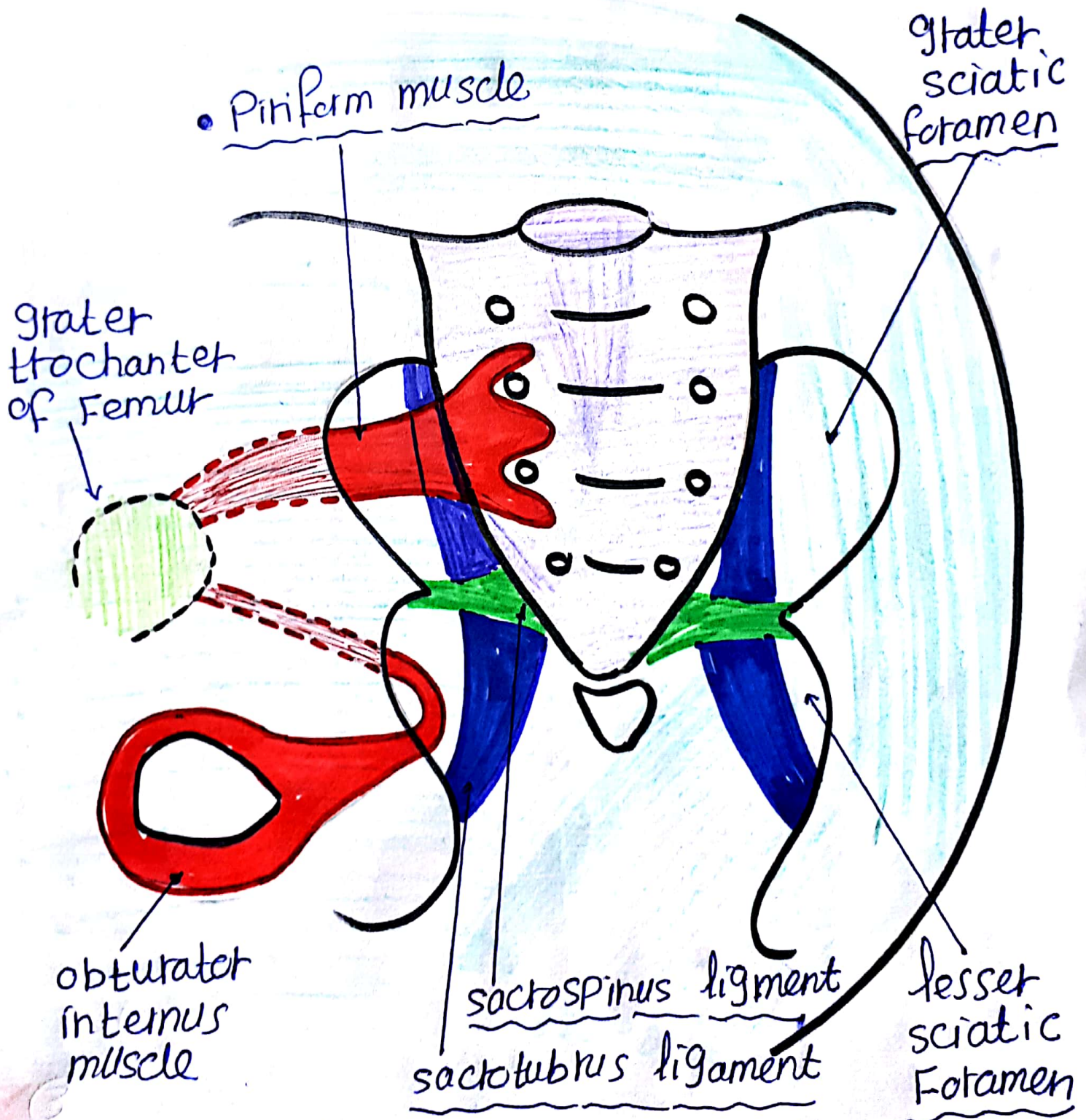

Beginning of Internal iliac A. and its divisions

M. g. breel



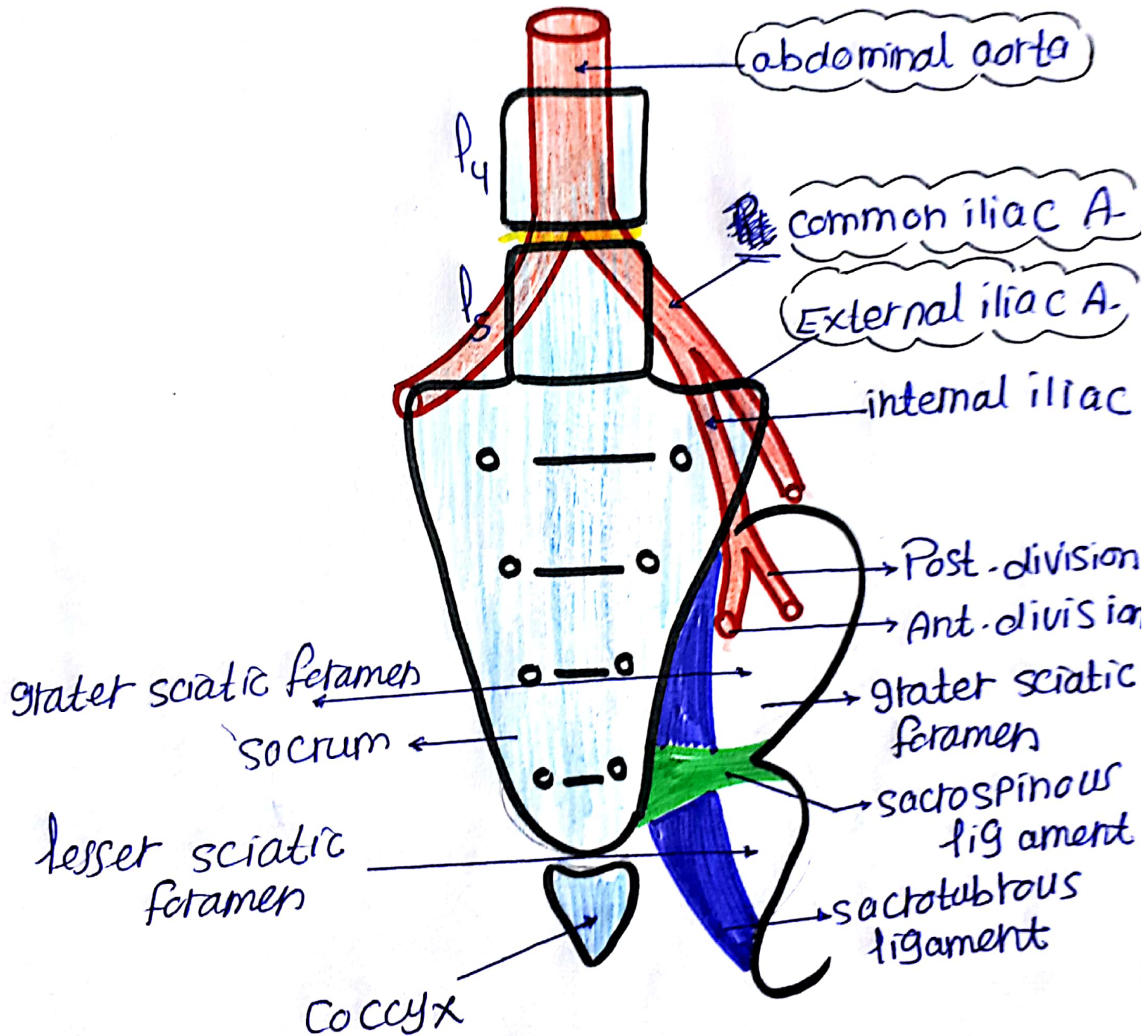

origin of levator ani muscle

M. Gibreel



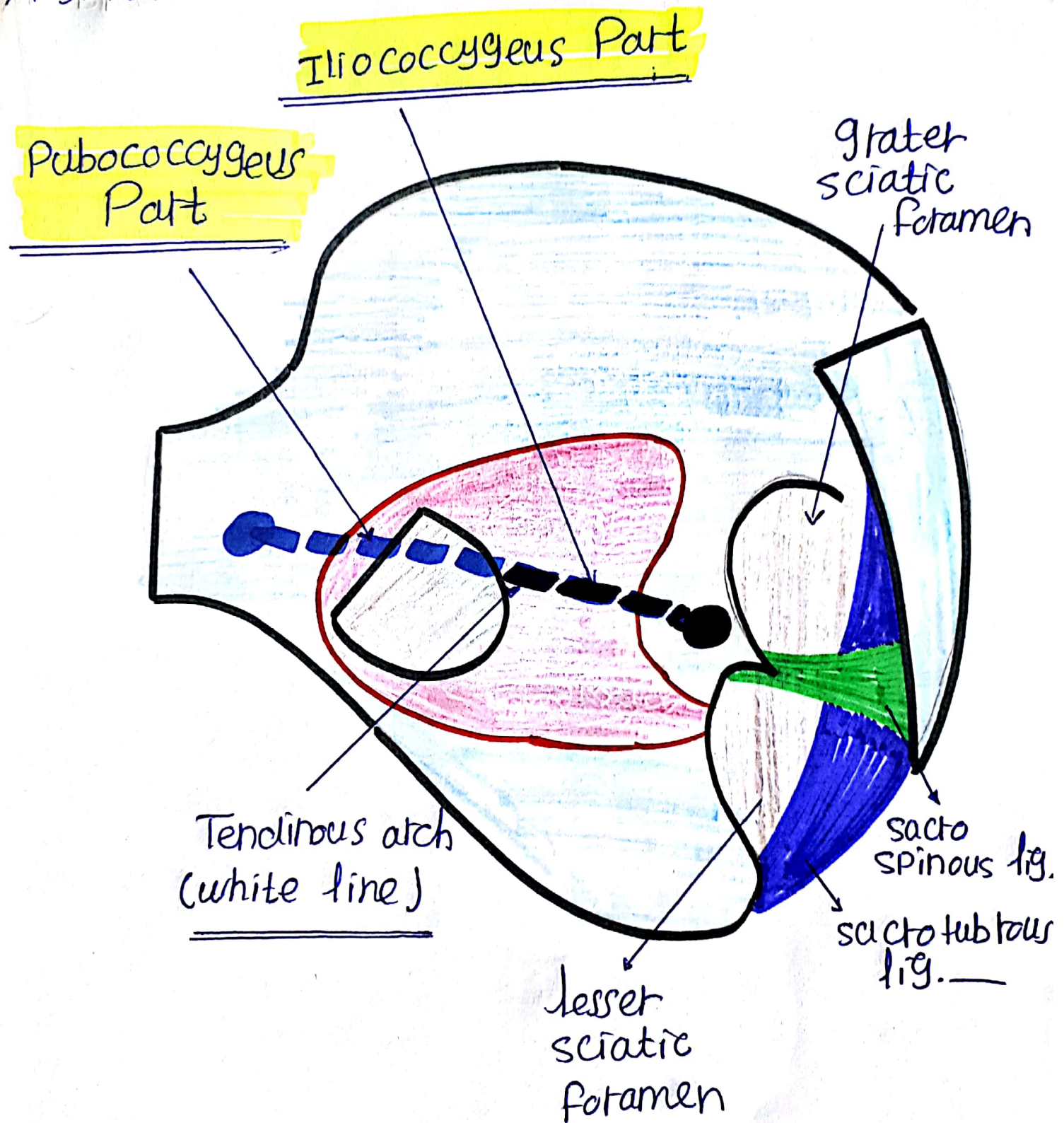

Insertion of levator ani m.

Attachment of Coccygeus in male & Female

N. gbleed



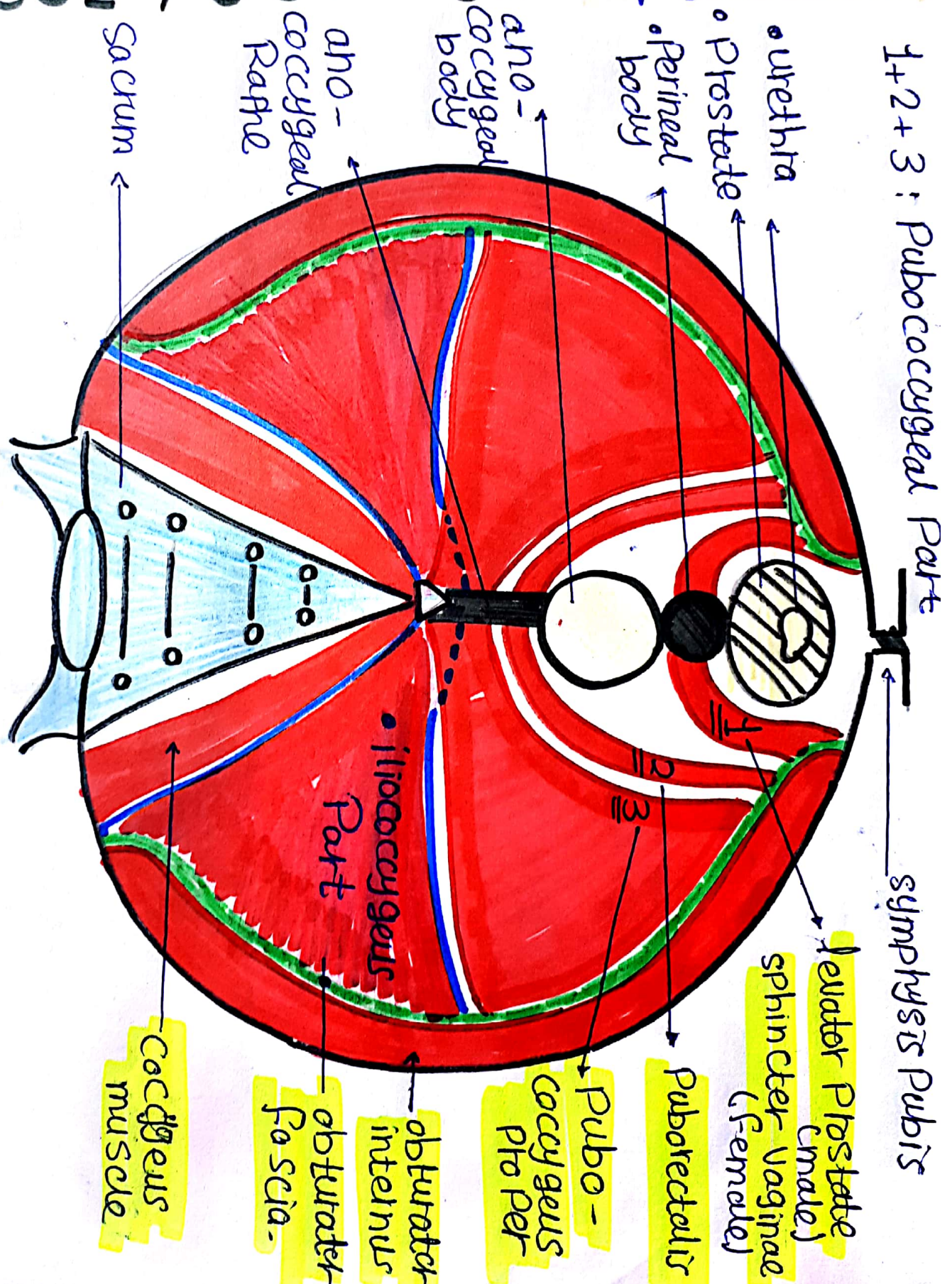

Relations of internal iliac A.

M.gbreel



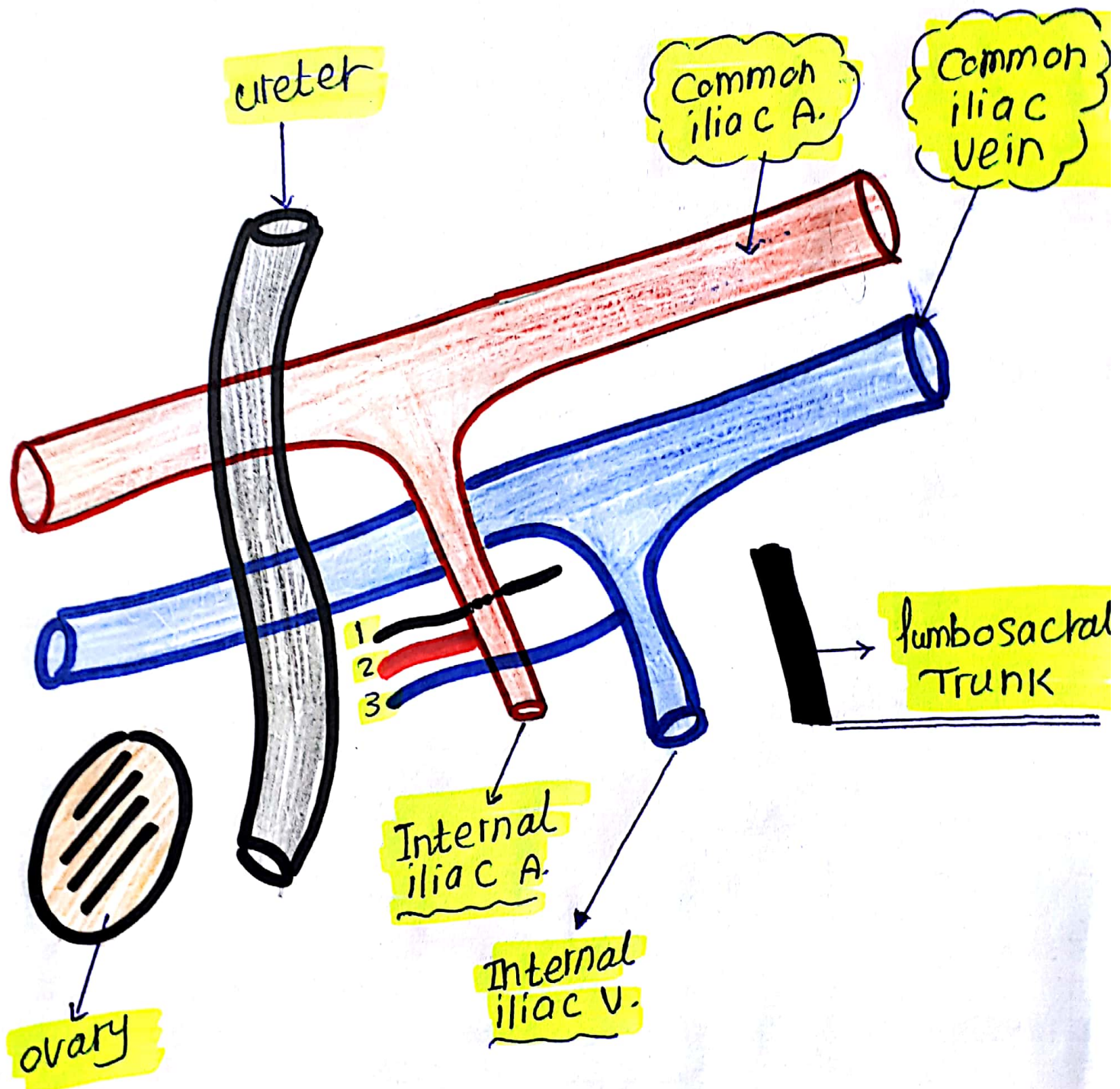

Branches of Post. division of

Internal iliac A.

- Psoas major
- Quadratus lumborum



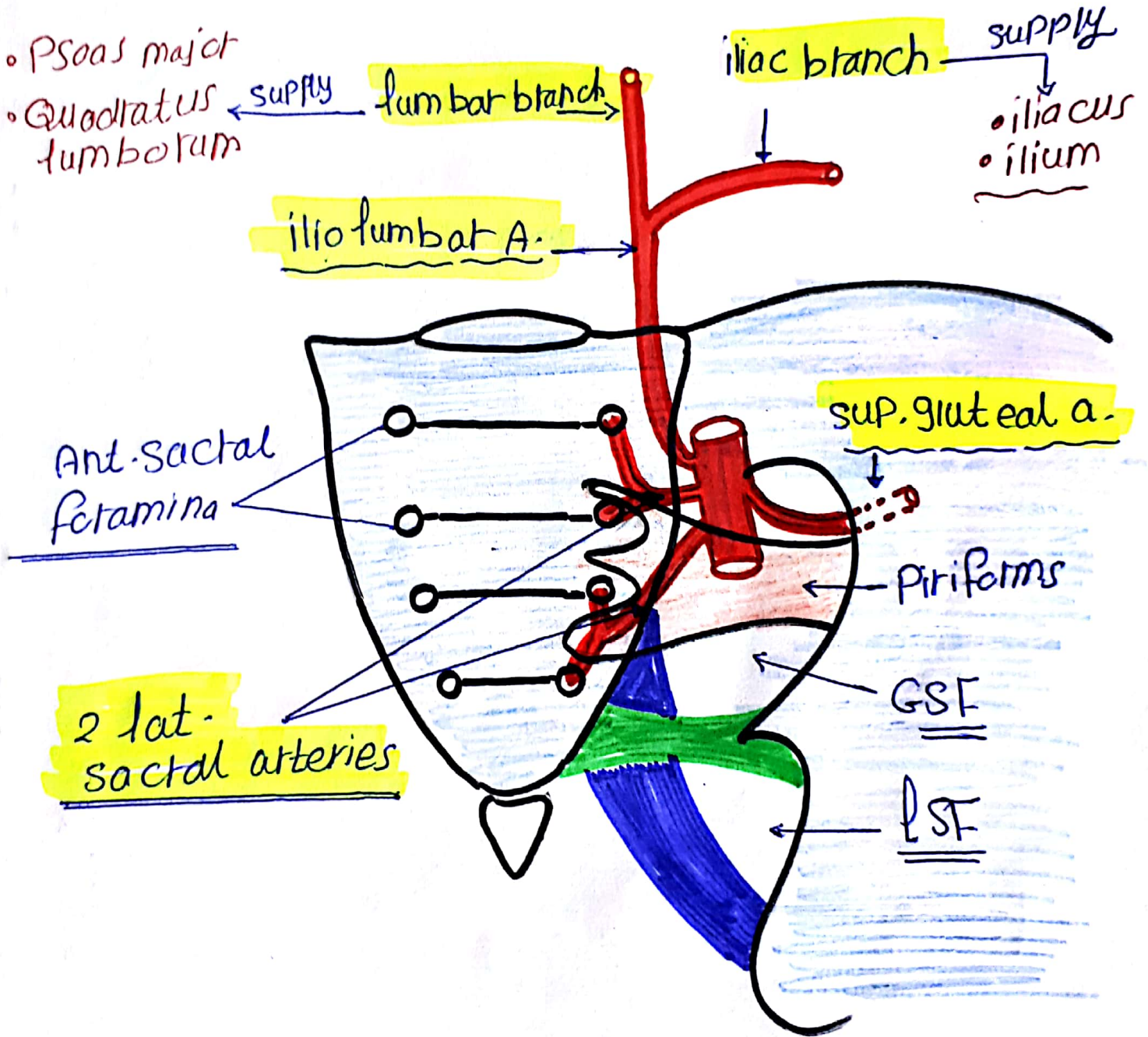

Branches of ant. division of Internal iliac A. male

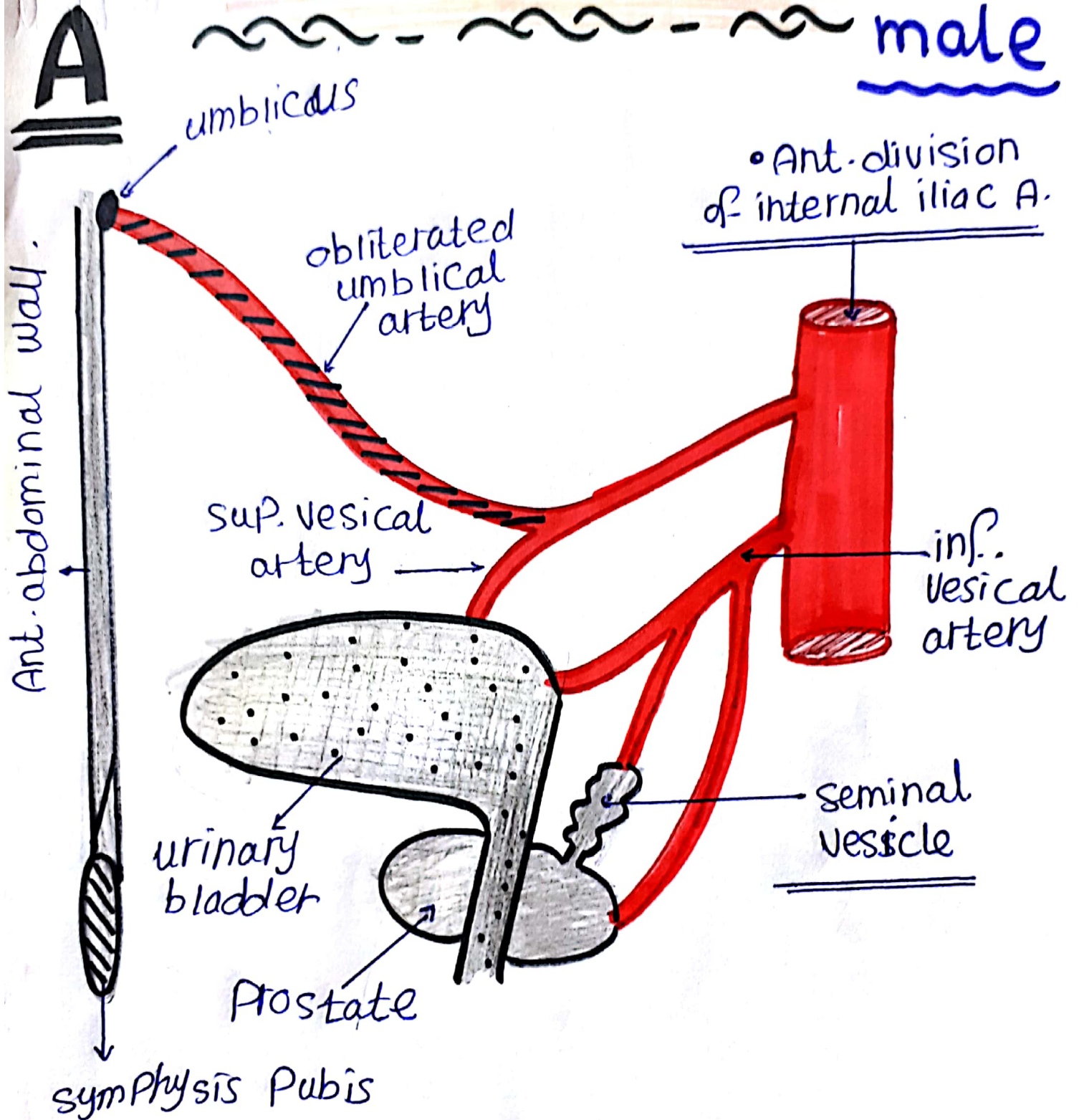

B
Ugbleed



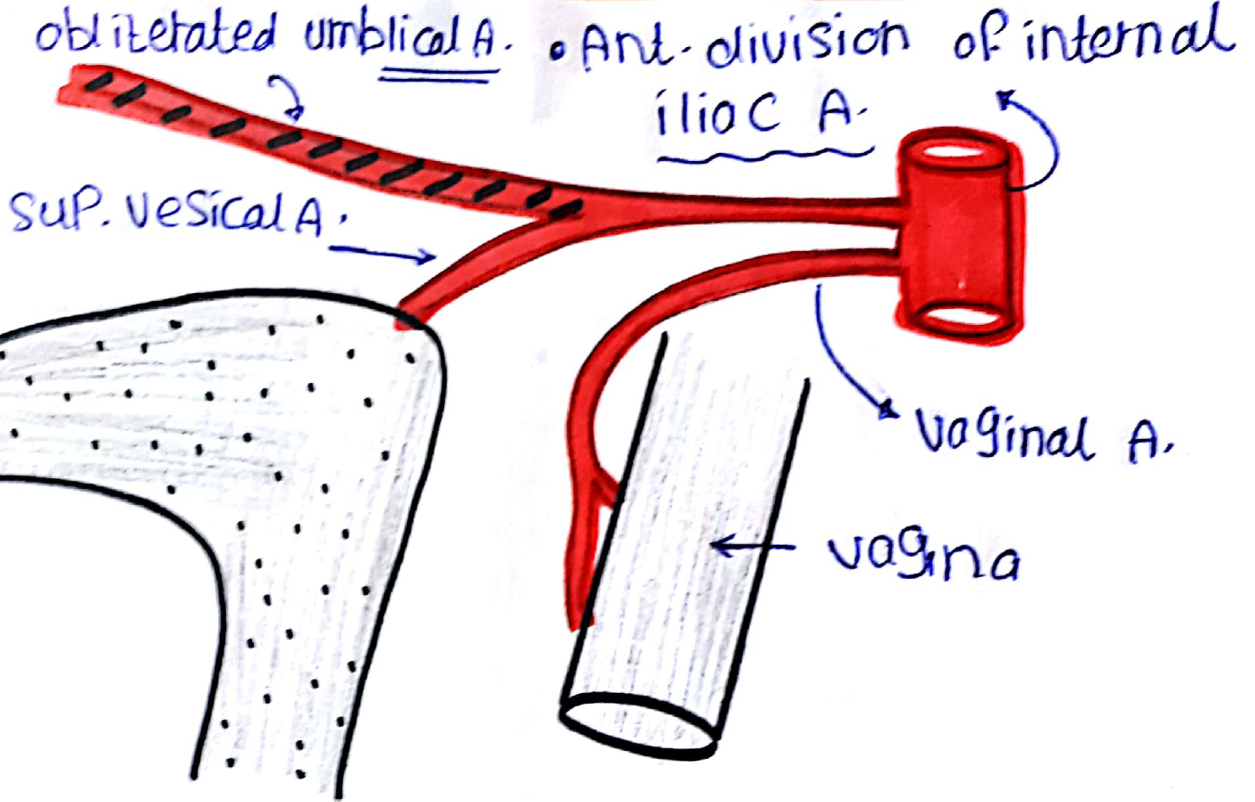

C





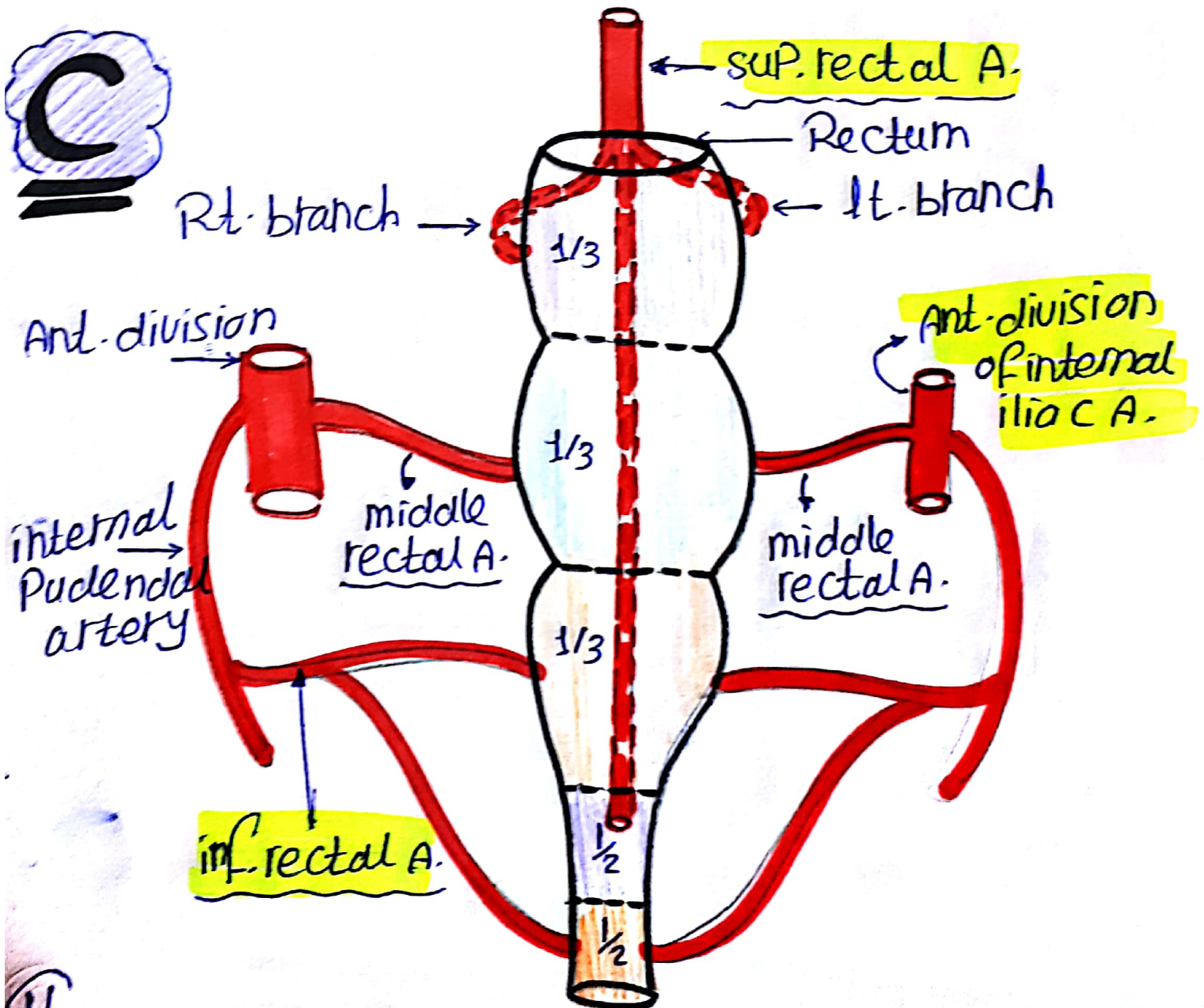

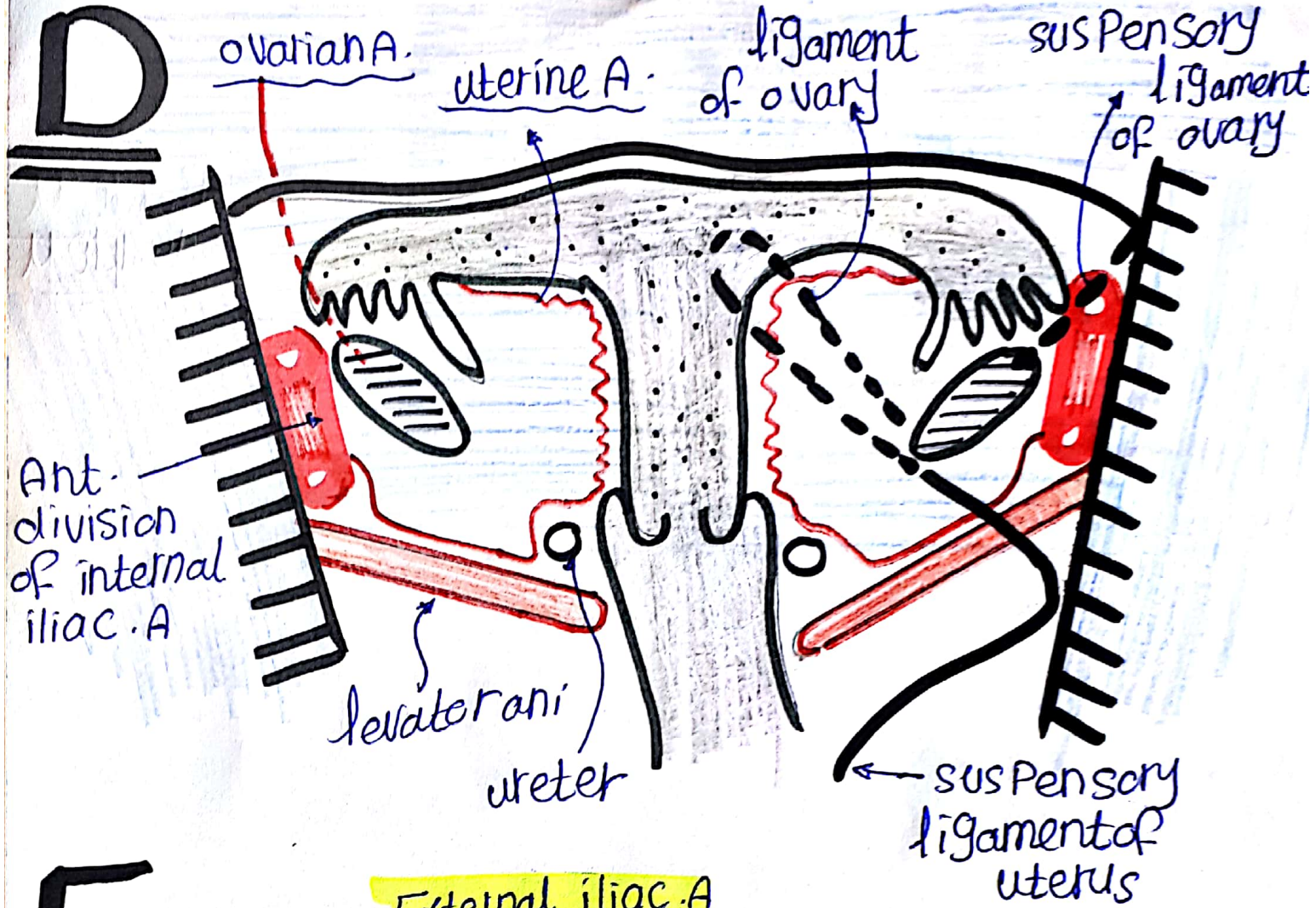

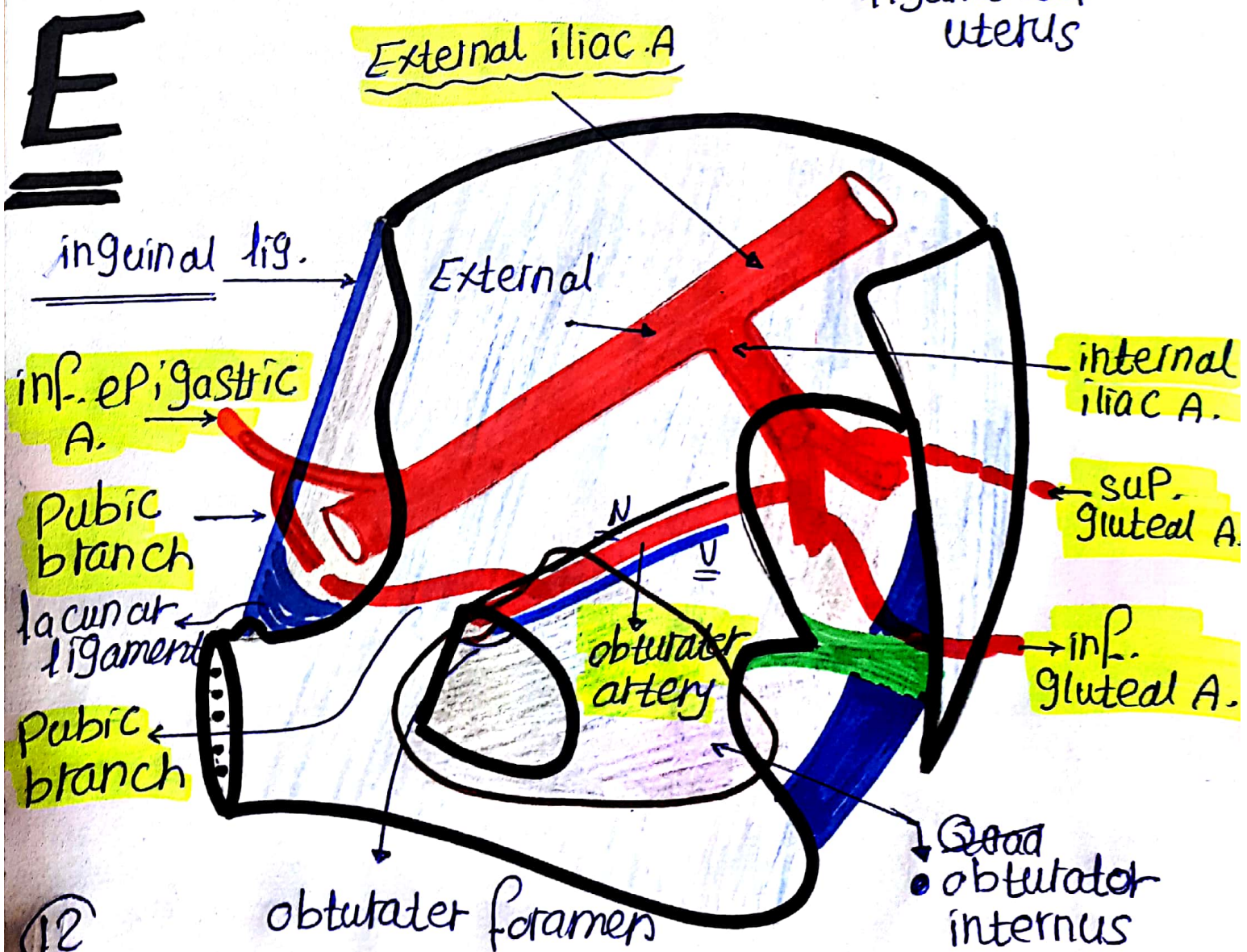

Median Sacral artery

M. gbreel



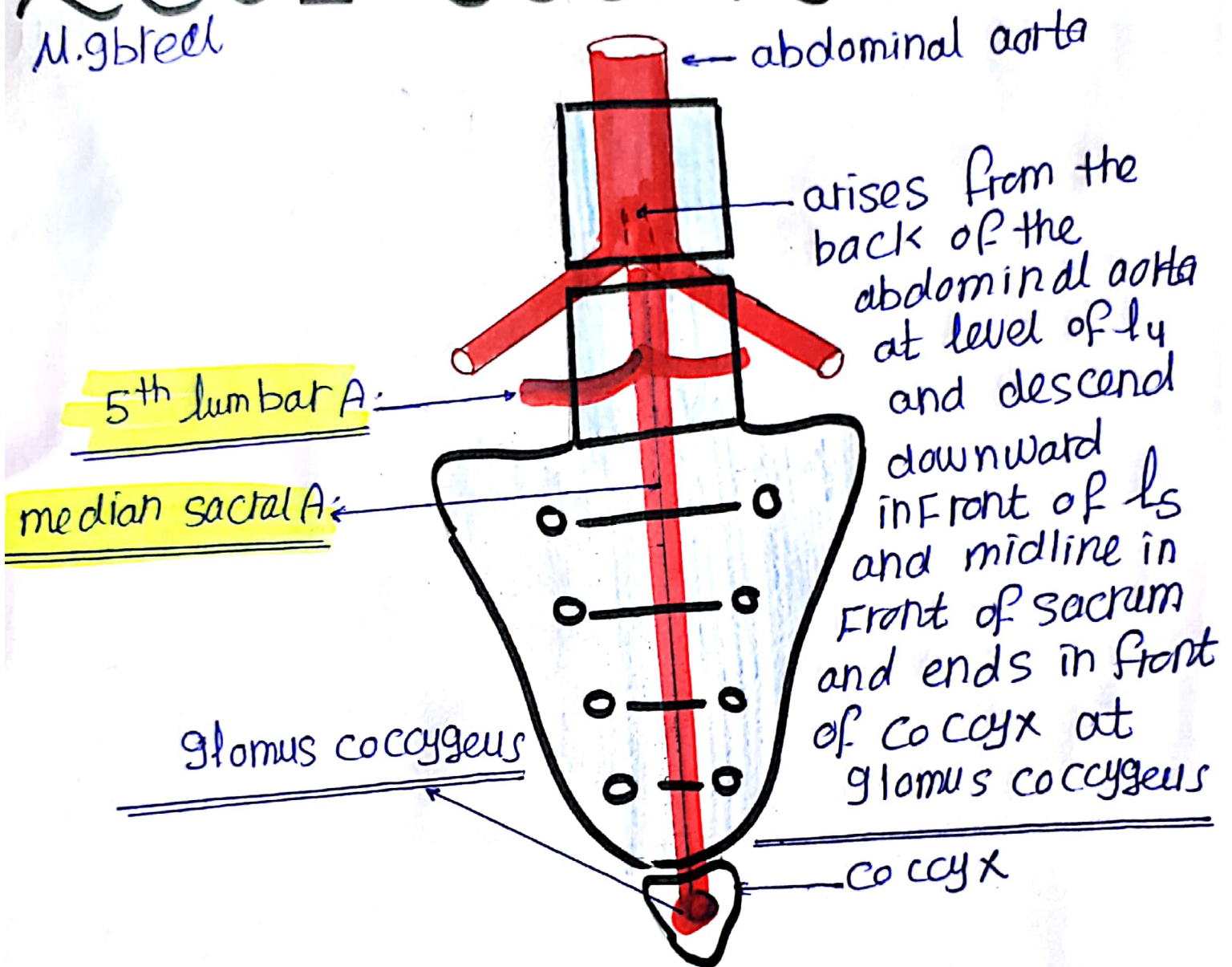

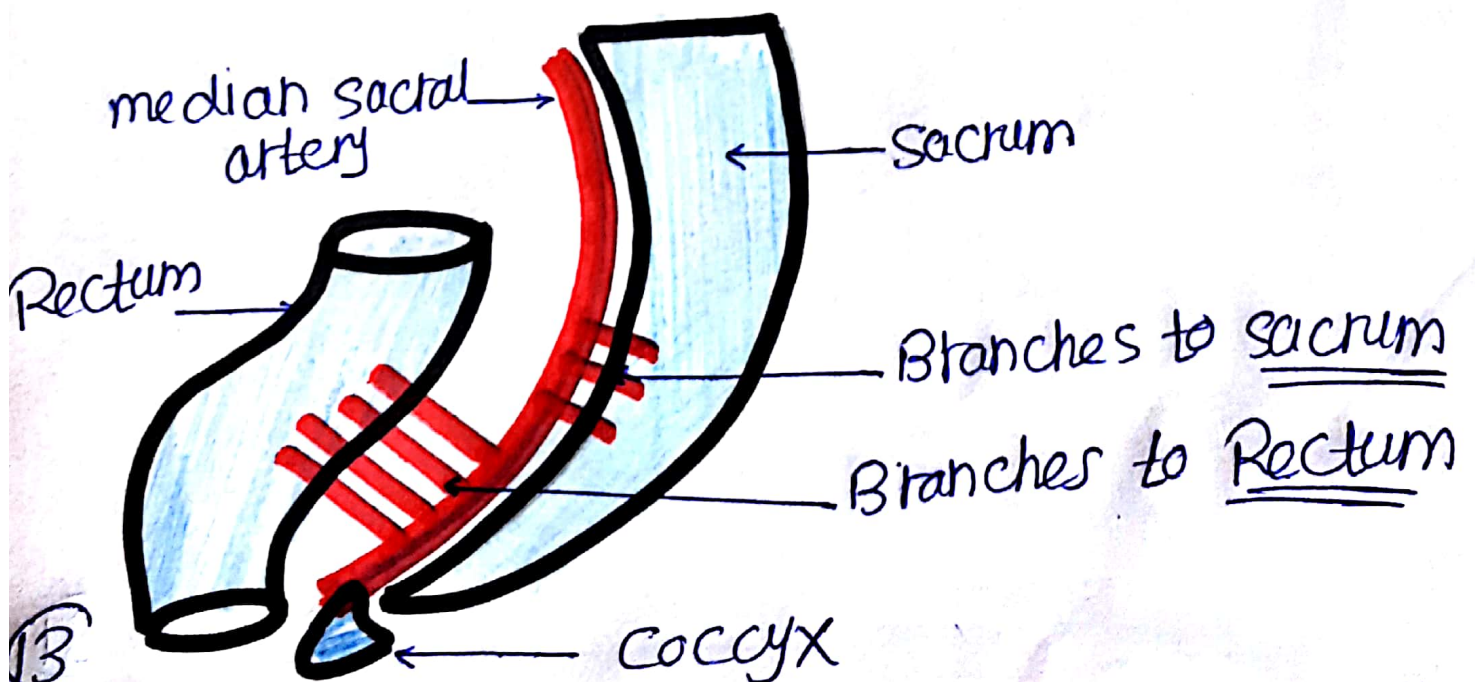

M. gbreel

Sagittal section showing relations & Peritoneum of Pelvic organ.

Umbilicus

• Median umbilical ligament

Coils of small intestine

Rectum

Recto-
Recto-Vesical
Pouch

Pubo-Prostatic
ligament

Retro-
Pubic
space

urogenital diaphragm

Ano-
Coccygeal
body

Recto-Vesical
septum

M. g. breel

Sagittal section showing relations & Peritoneum of Pelvic organ.



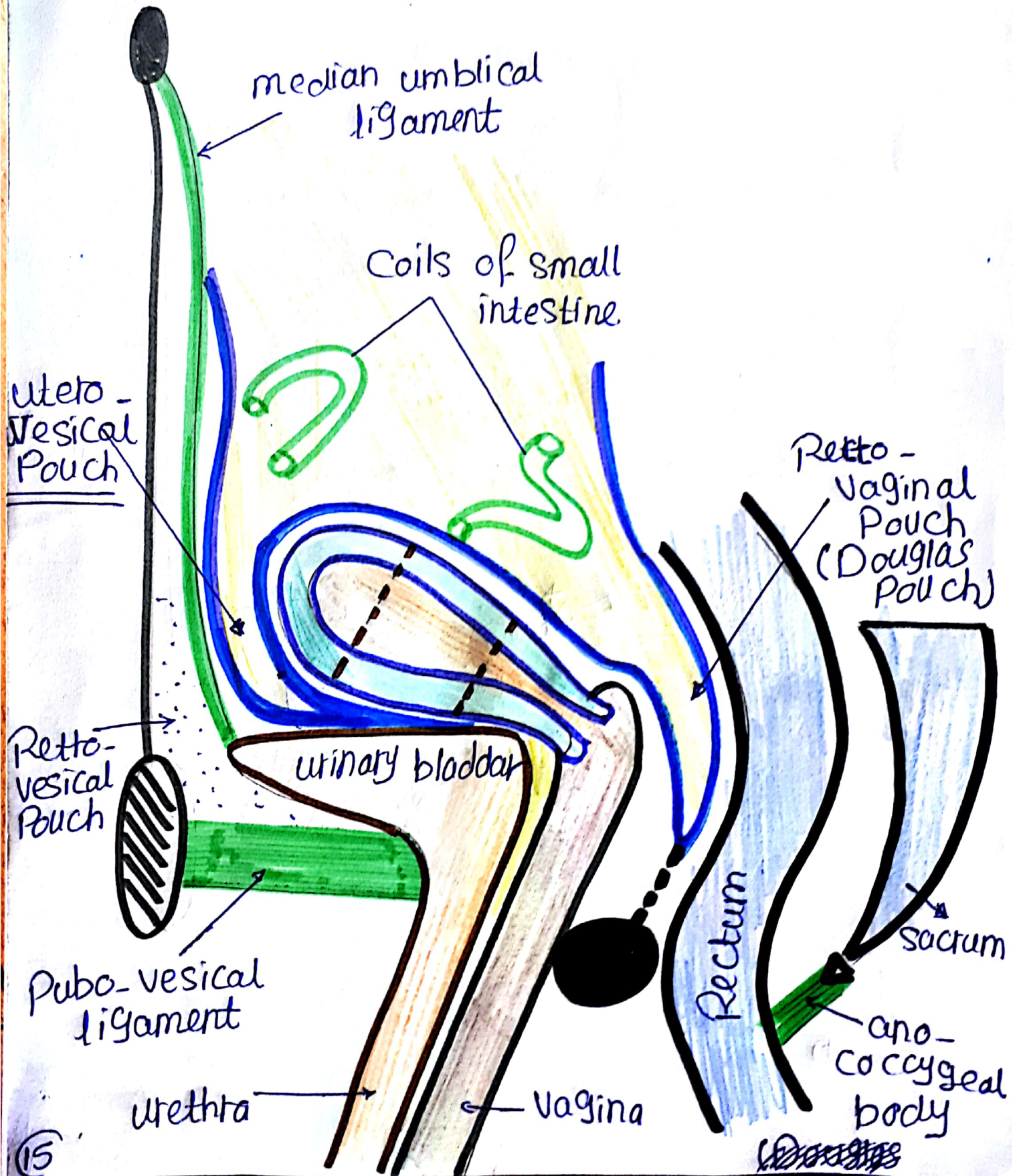

Relations of base of urinary bladder



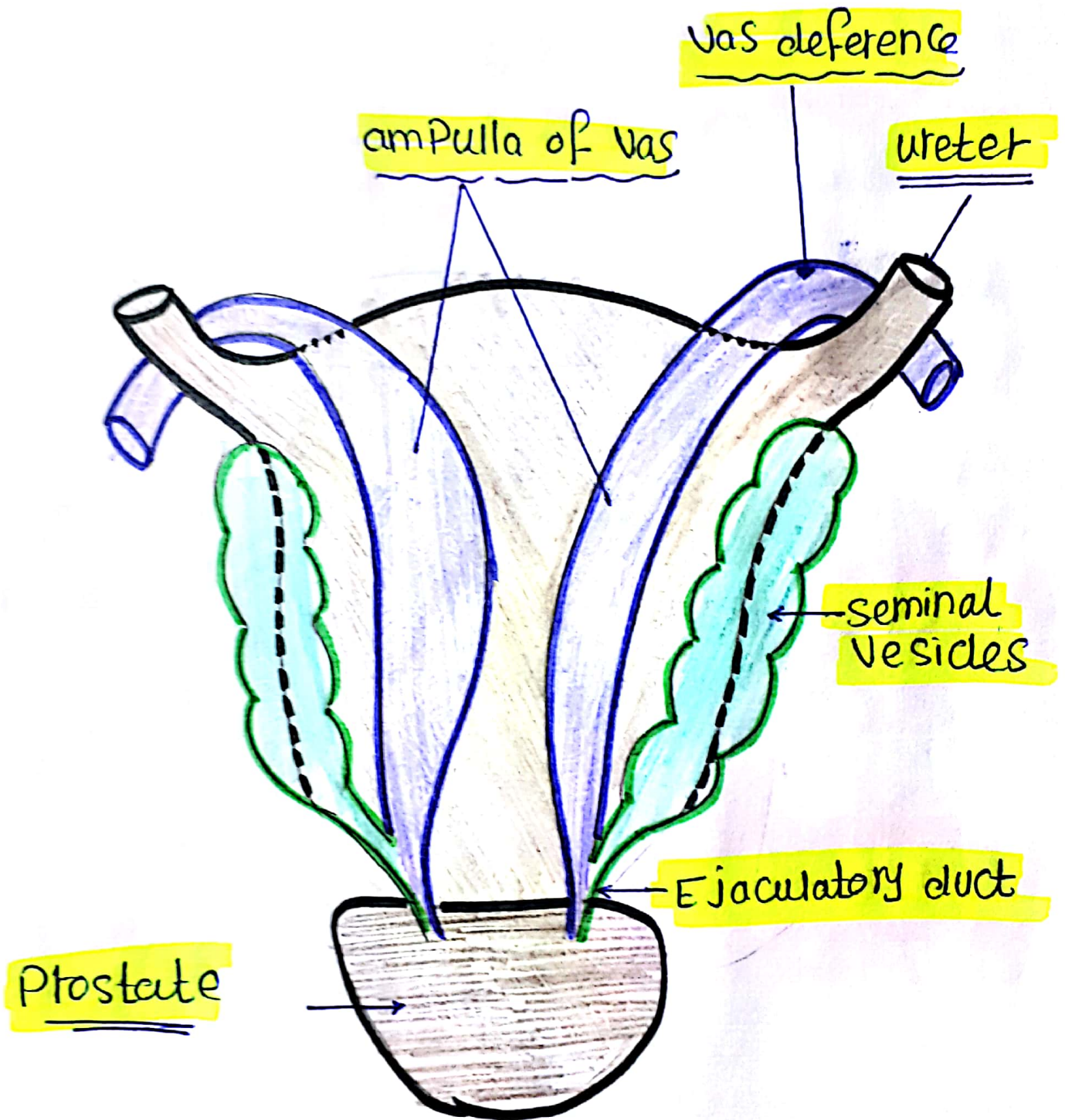

Coronal section showing Para-Vesical Pouch & lat. ligament of urinary bladder



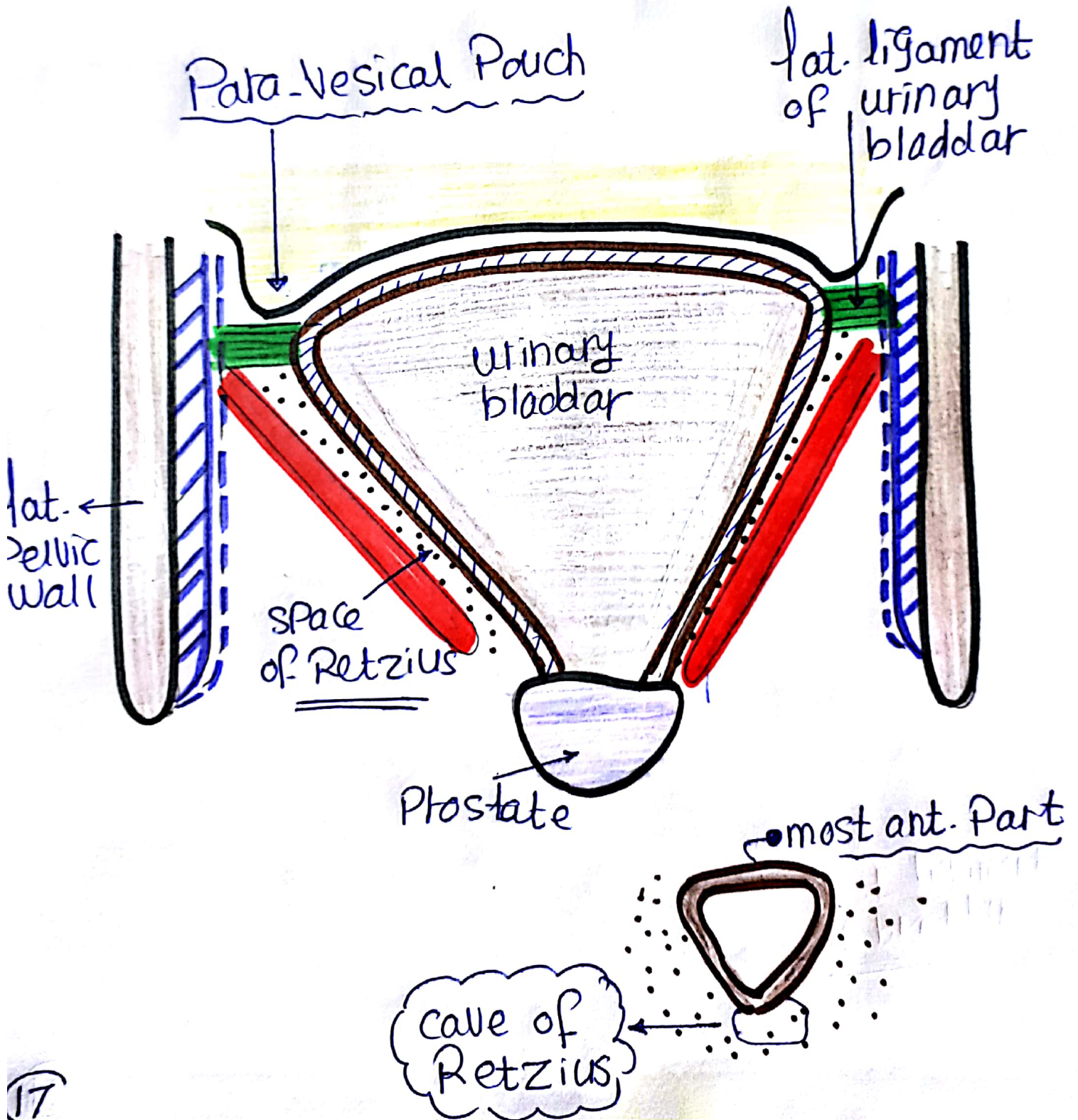

Ligaments of urinary bladder



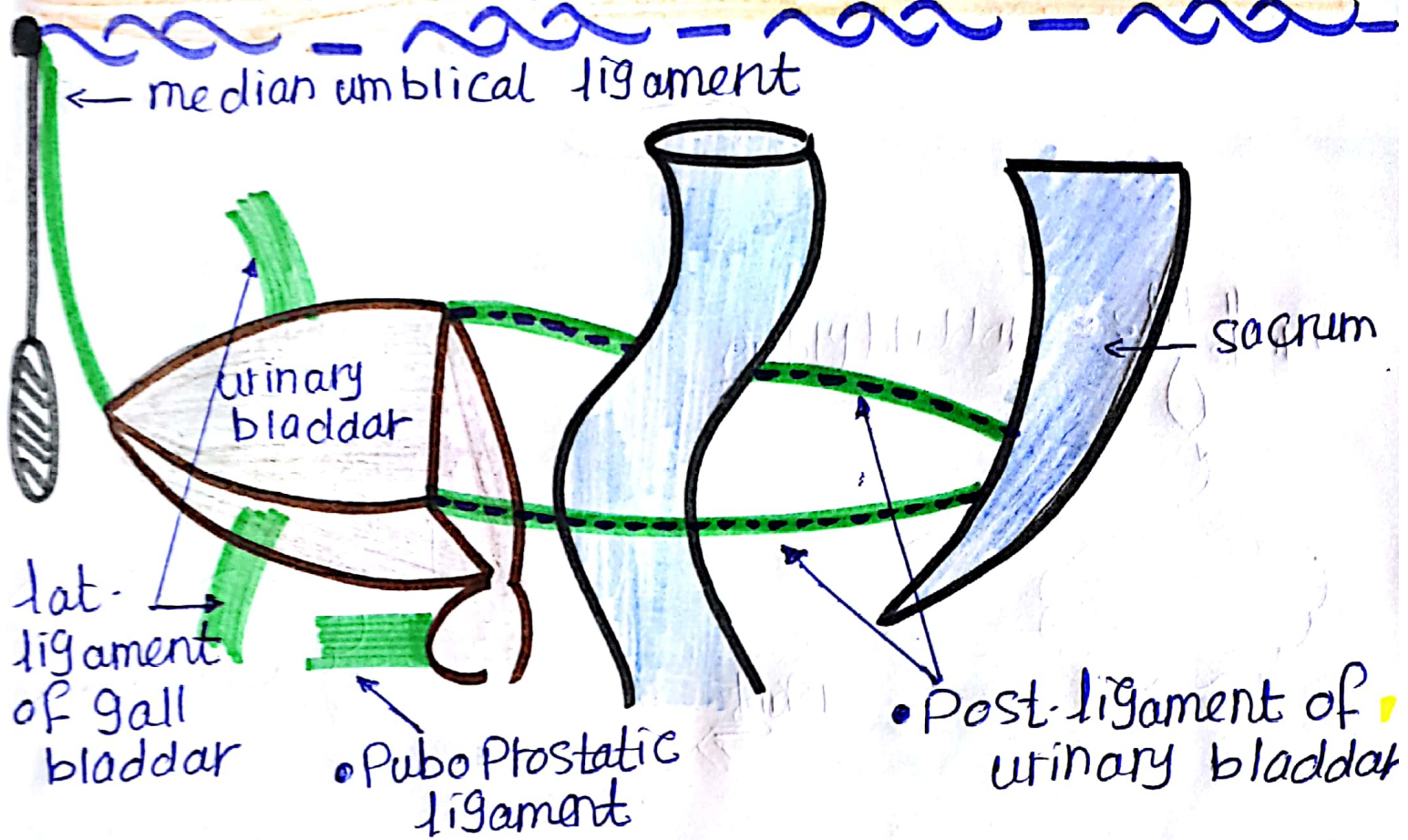

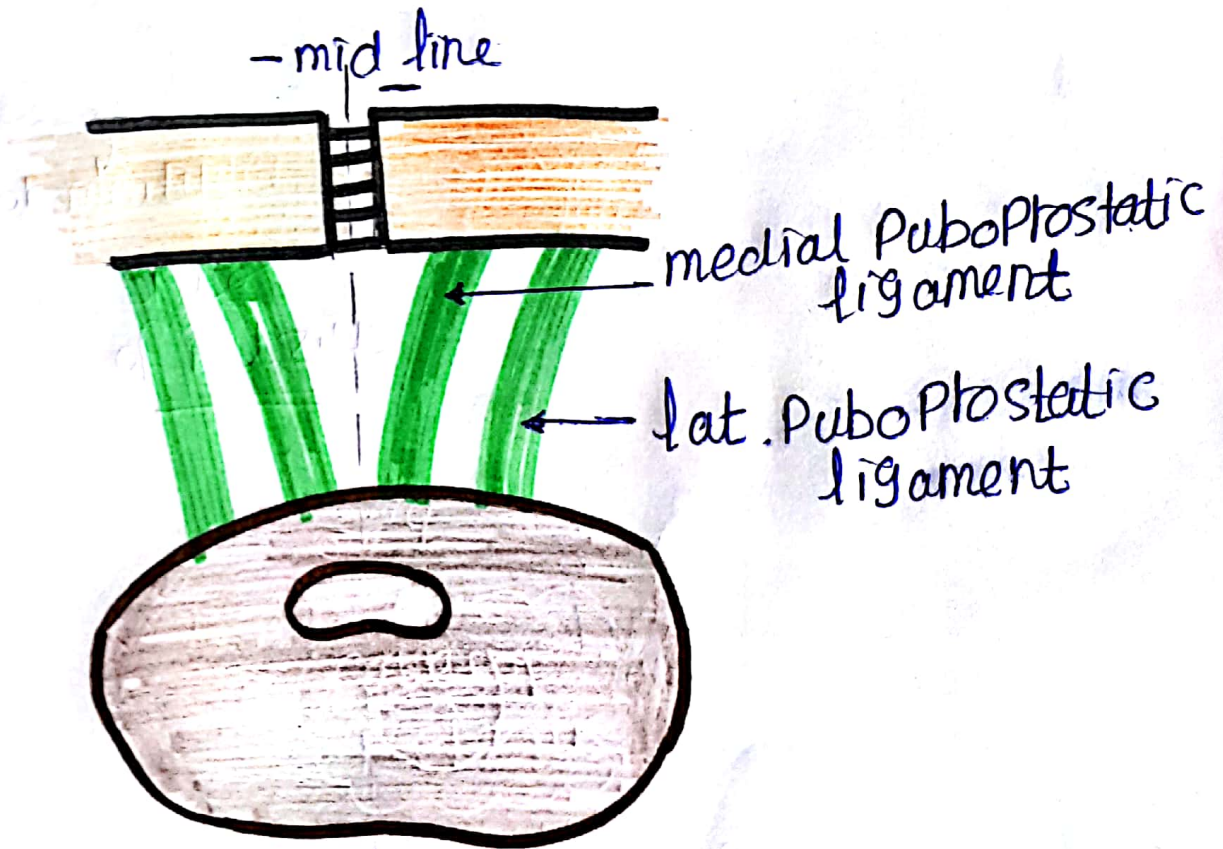

Interior of urinary bladder

Trigone

Interurethric crest

empty bladder

• slit in shape

Ureteric orifice

1 inch

ureteric orifice

Trigon

• Trigone

• uvula vesica

Internal urethral orifice
or meatus

Rugae
(elevations of
mucous
membrane)

Prostate

Prostate

M. gbreel



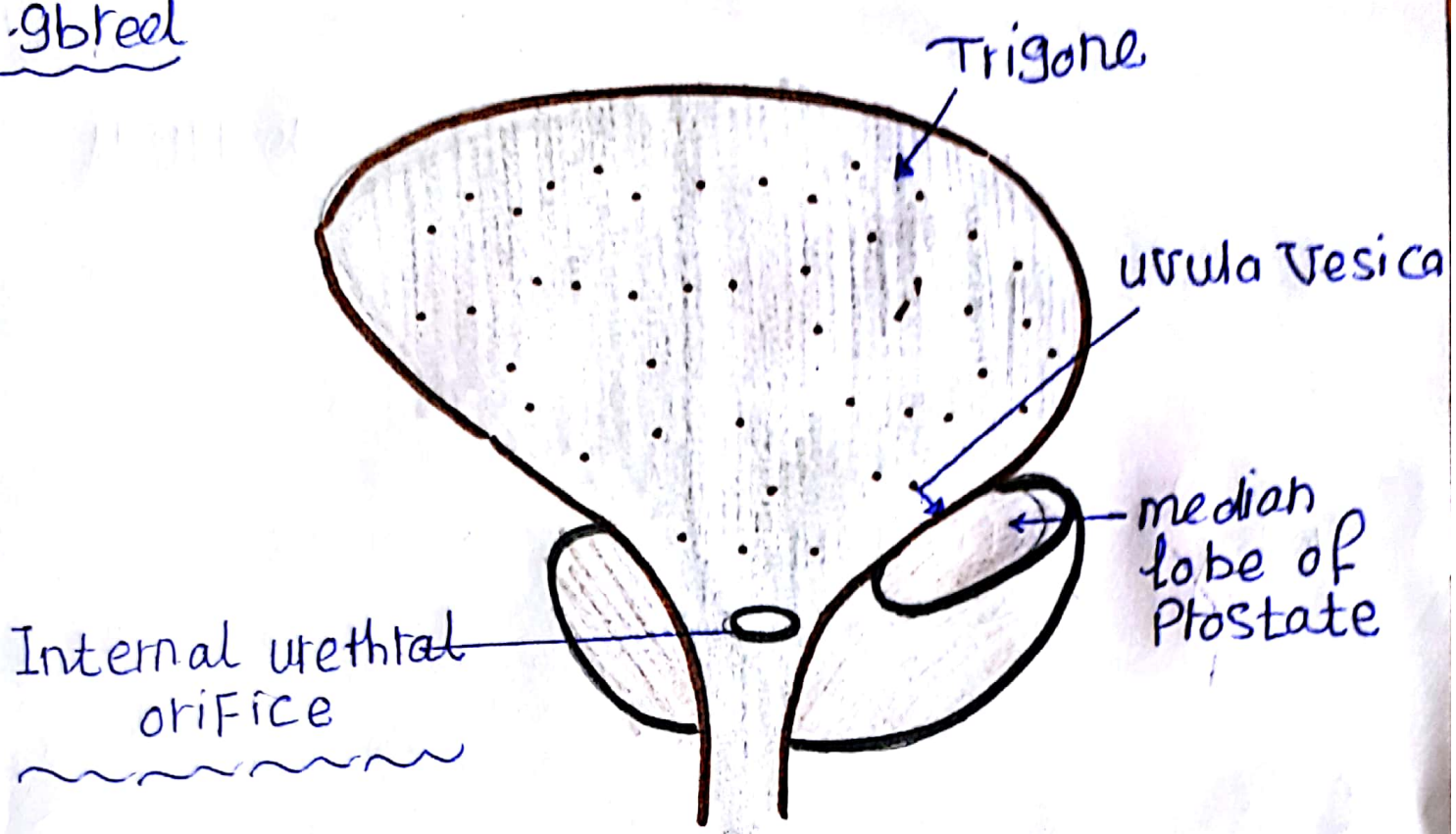

Venous drainage of urinary bladder



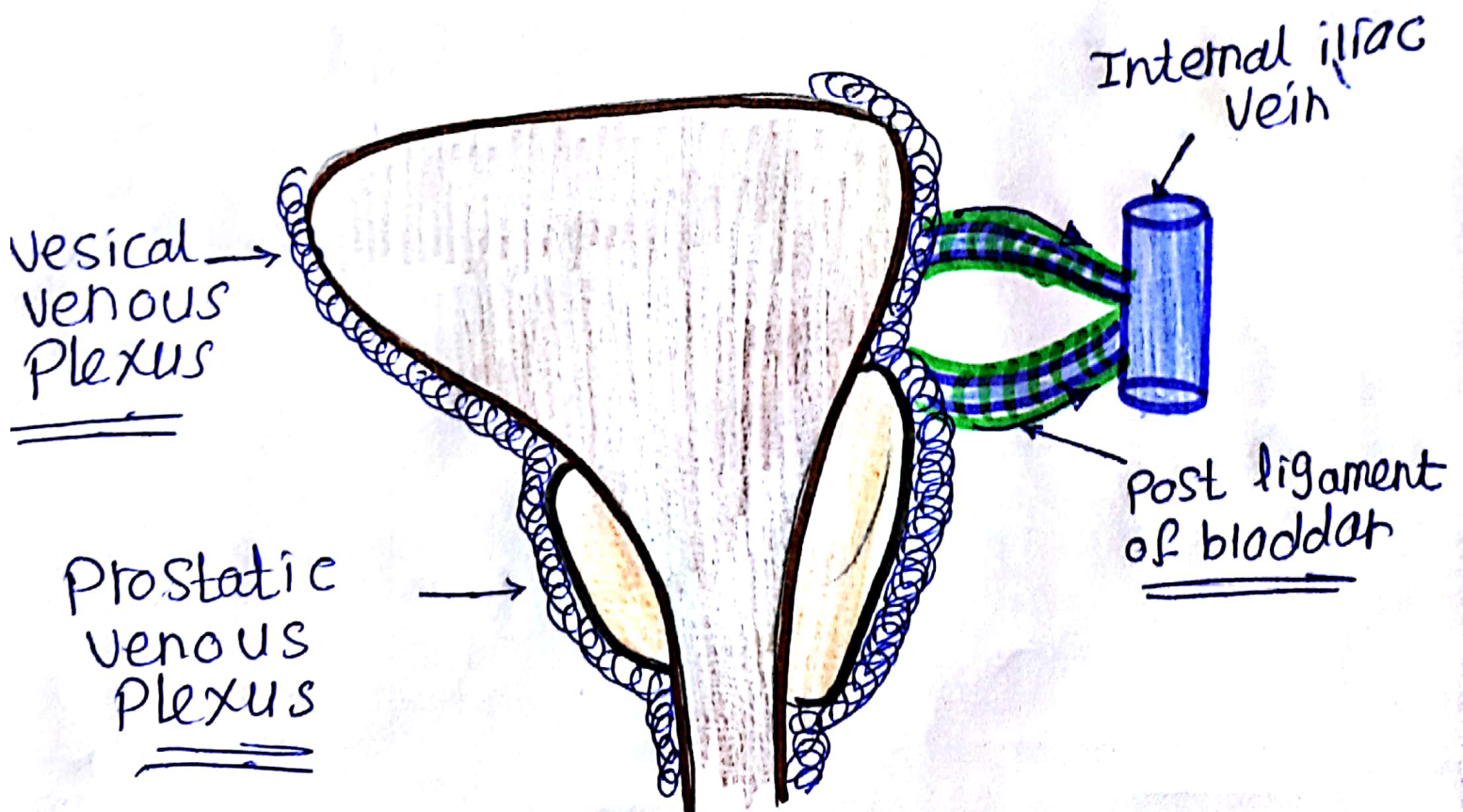

Parts of the urethra

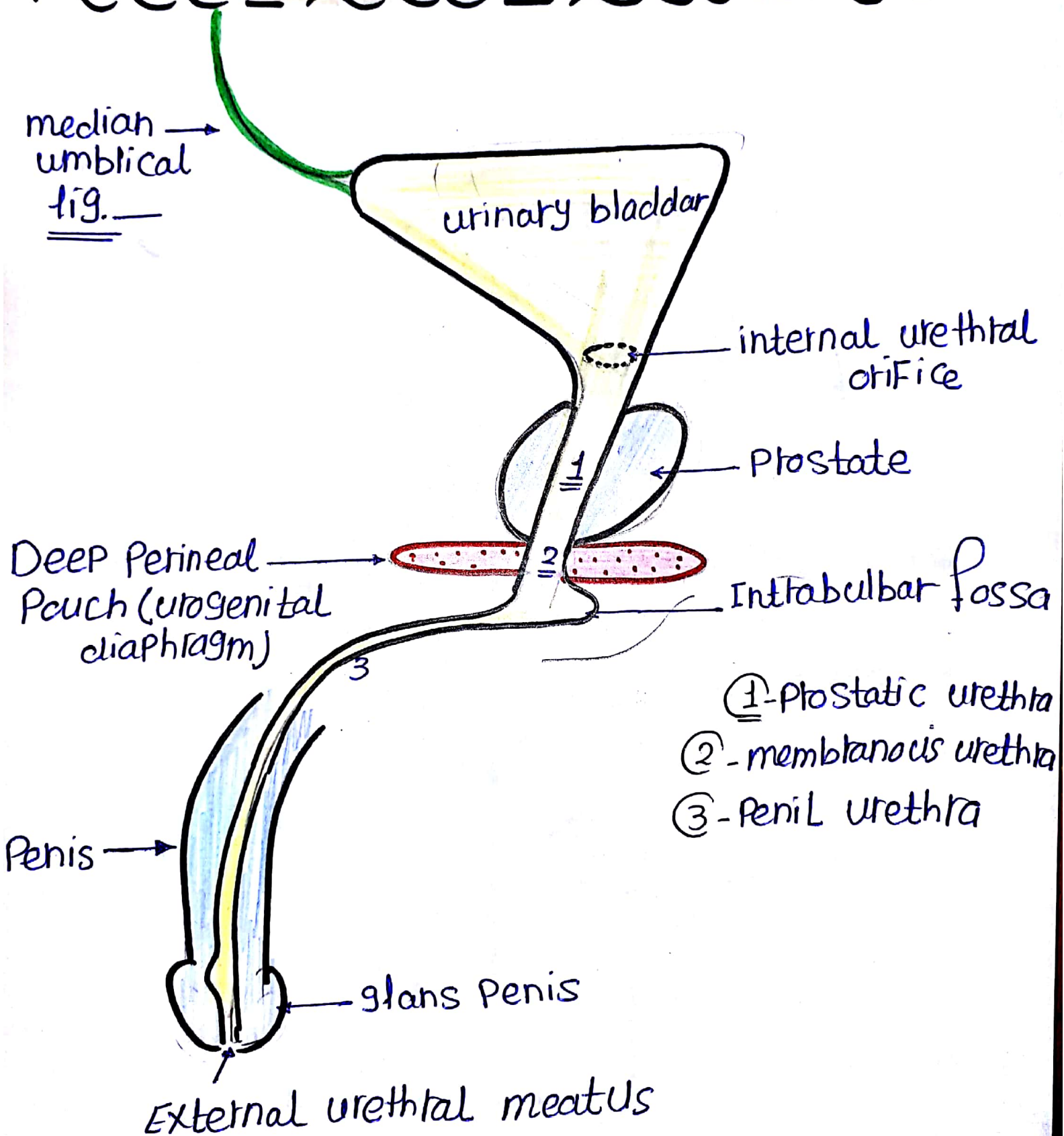

Prostatic urethra

Transverse section

Ant

Glands of Prostate



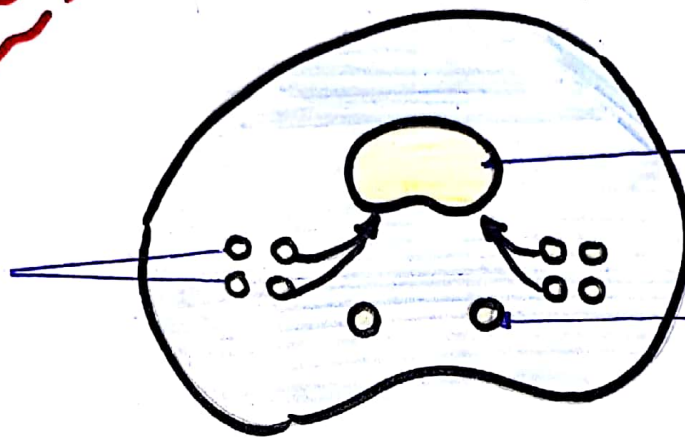

Prostatic urethra

ejaculatory duct

Post



ejaculatory duct

Prostatic utricle

Post. wall of Prostatic urethra



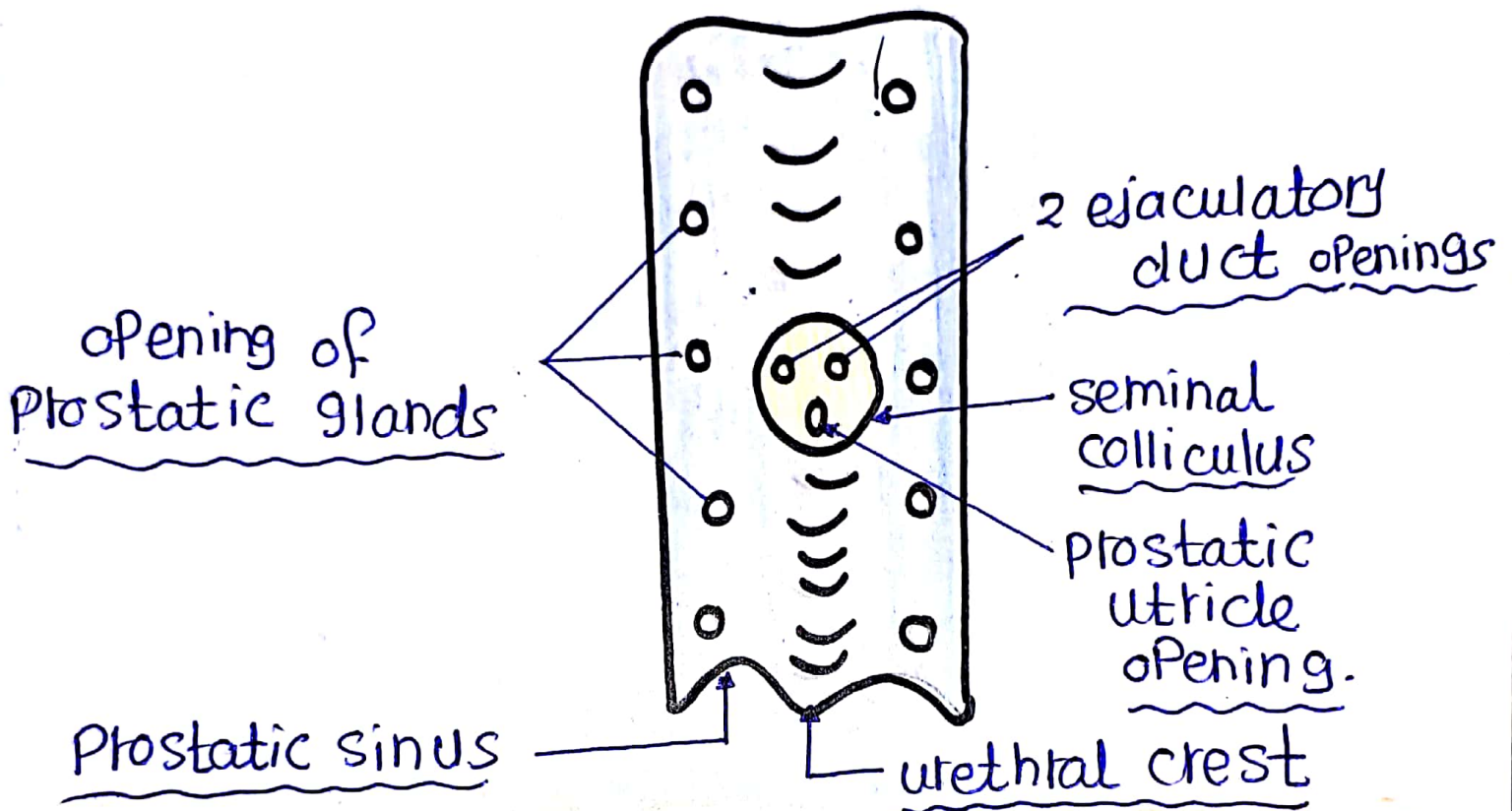

membranous urethra



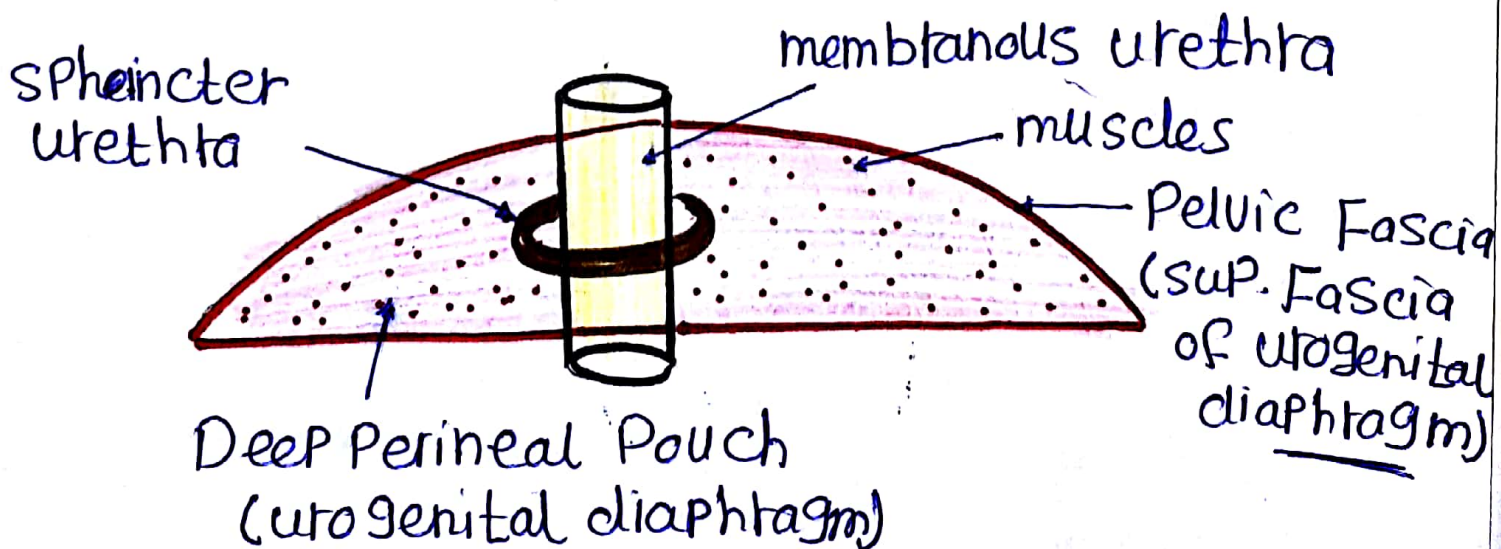

Penile (spongy) urethra



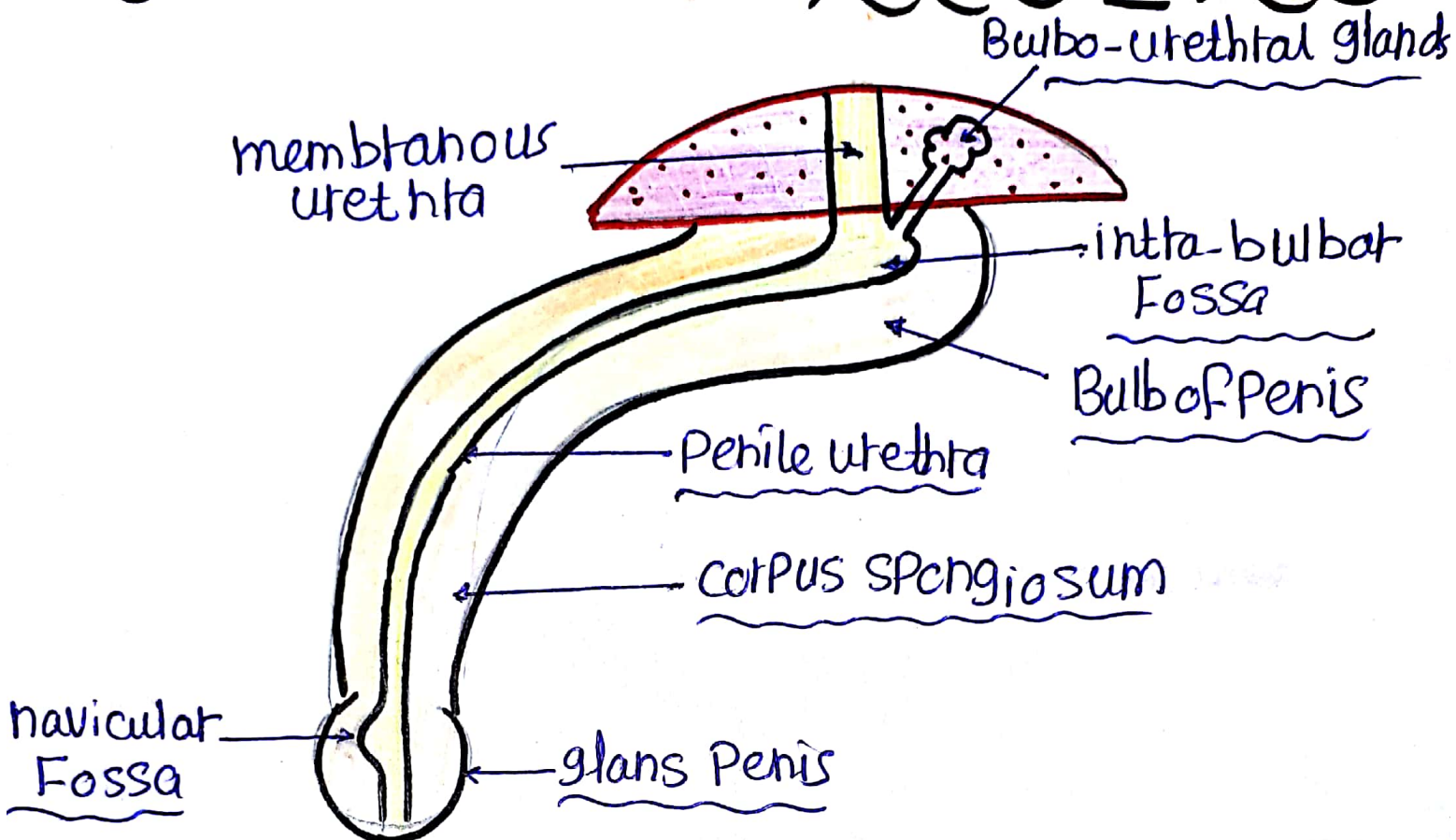

Internal & Ext. urethral sphincter



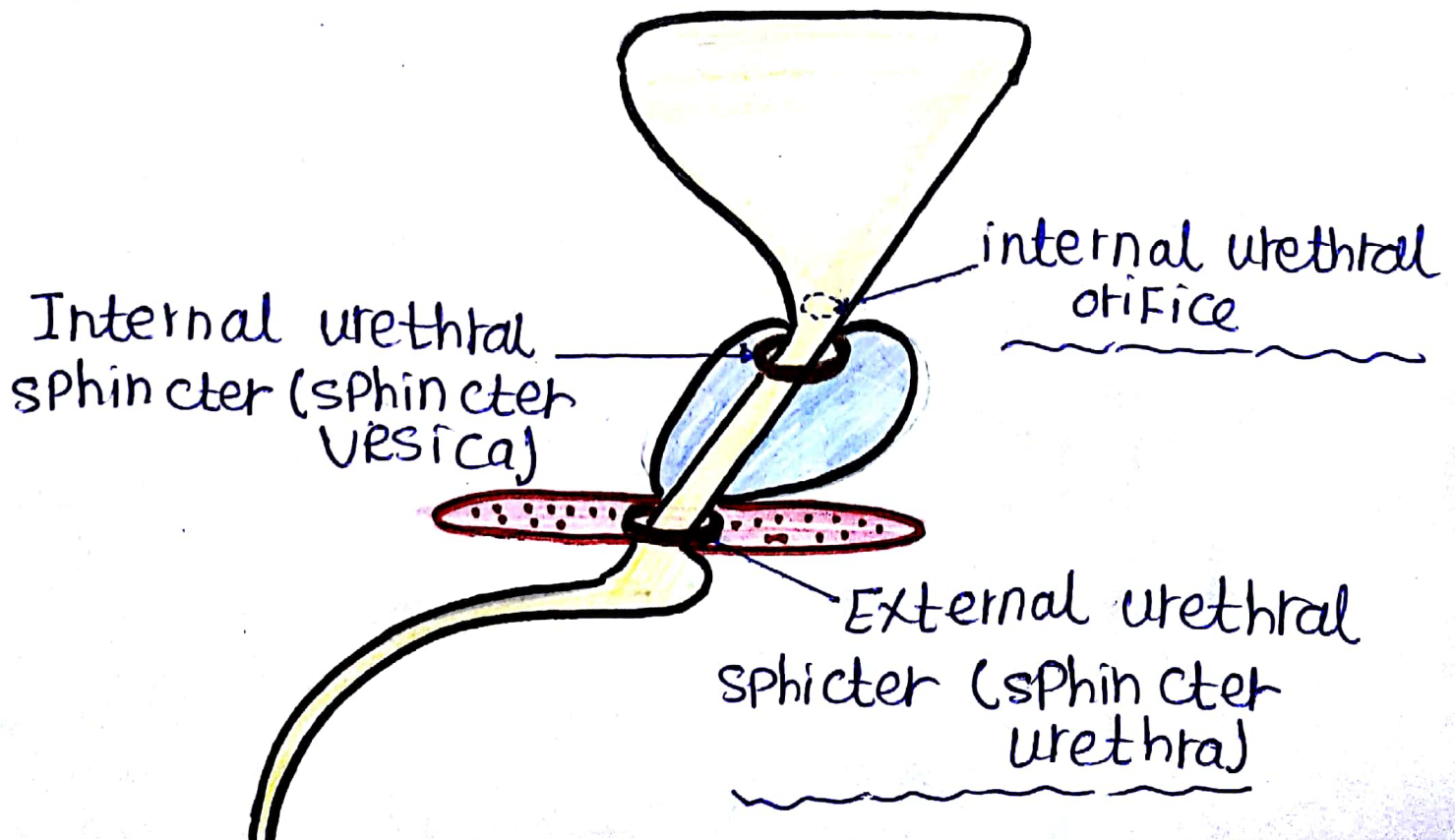

Course and relation of Vas deferens



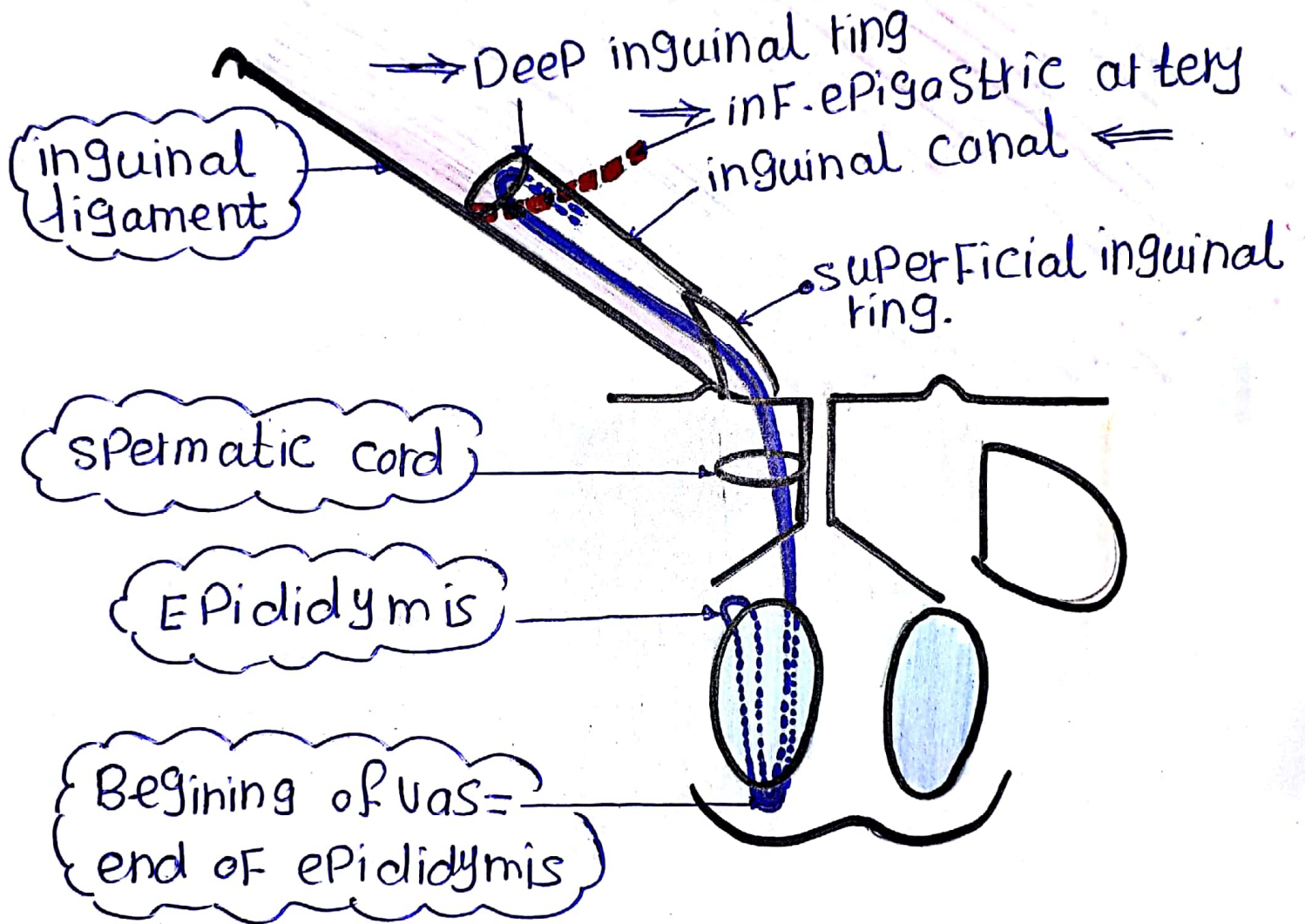

Relations of the ovary

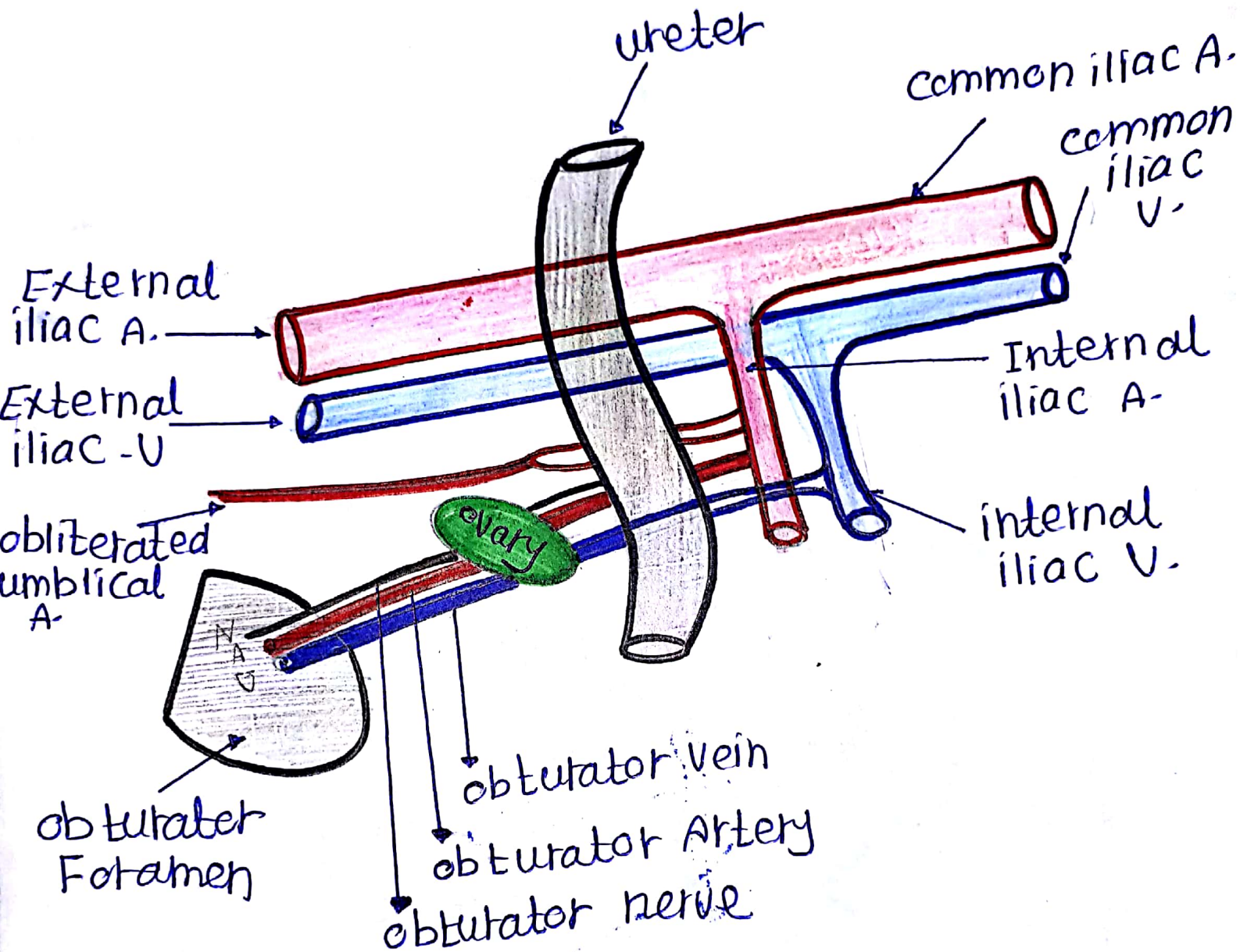

Ligaments of the ovary

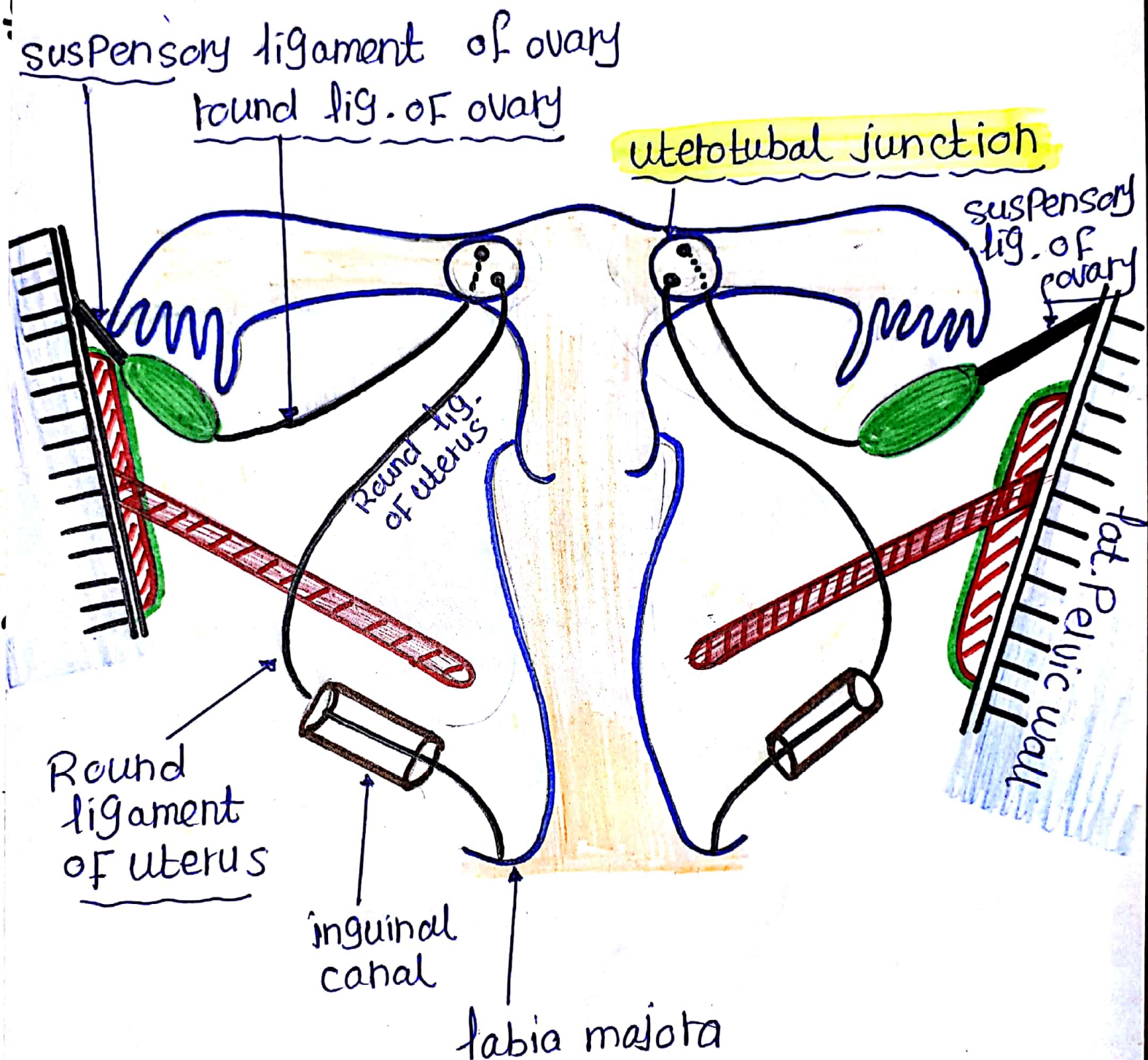

Mesovarium

A-



Position of uterus



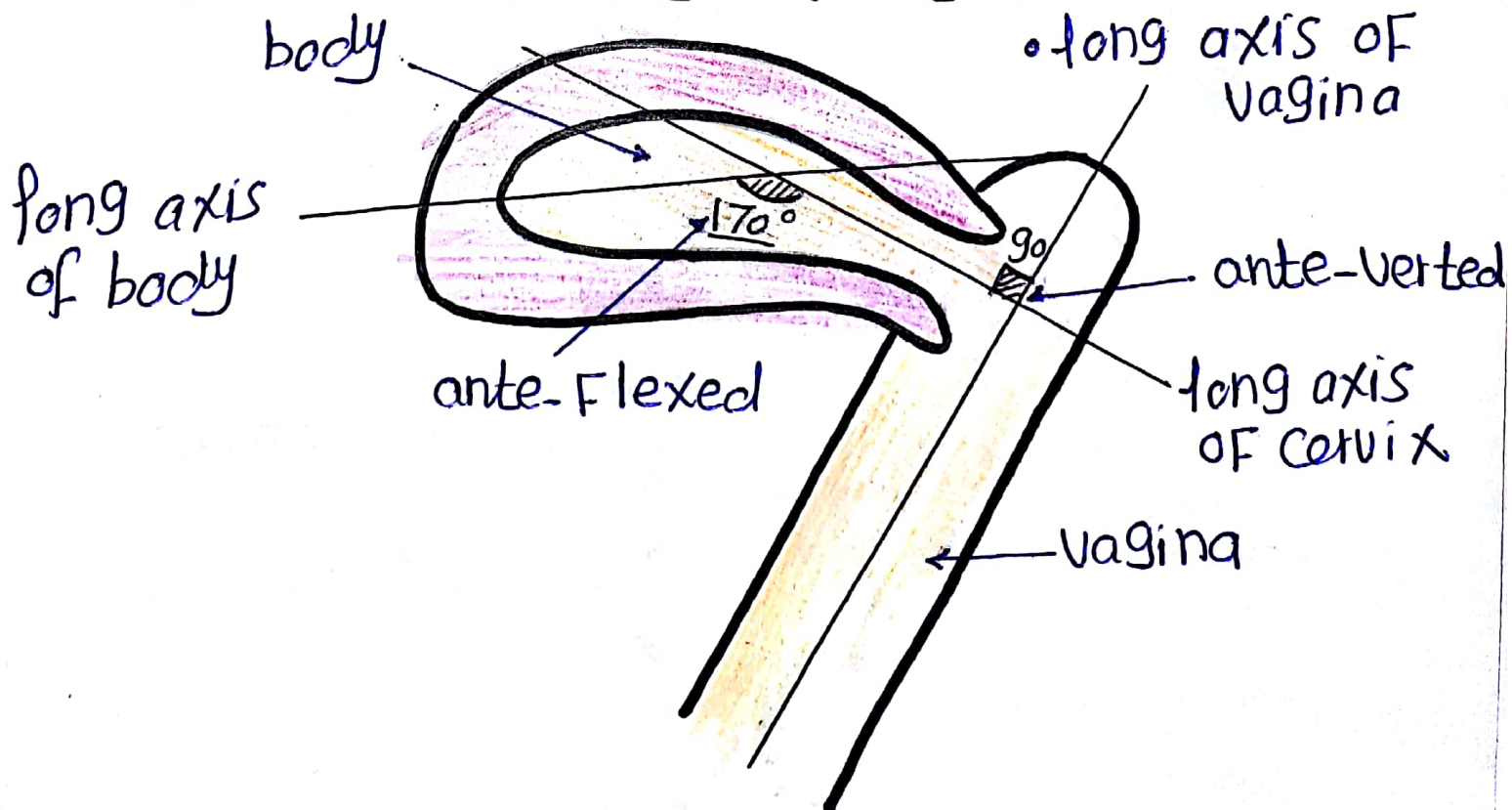

Parts of uterine tube →



Divisions of uterus →



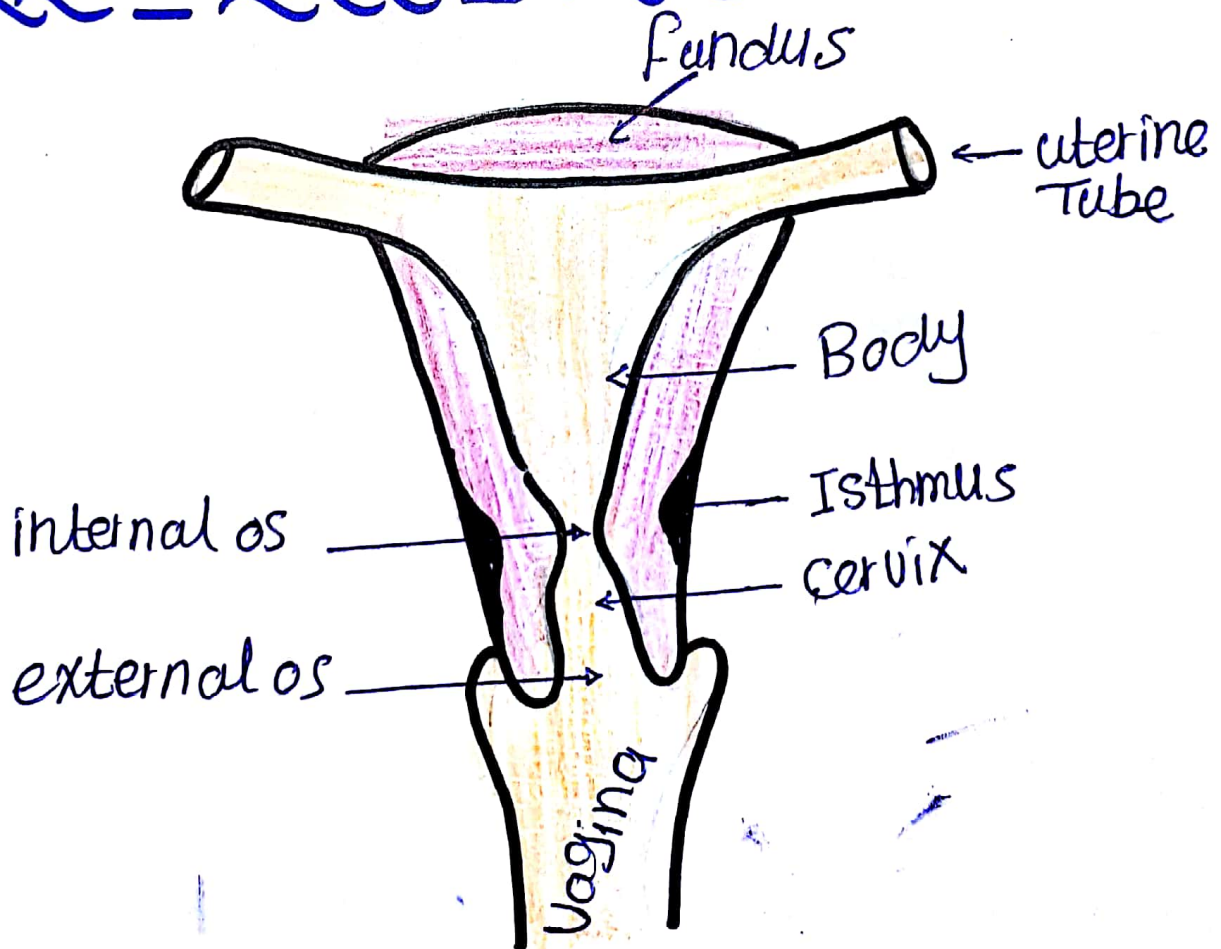

Lymphatic drainage of Female G.T



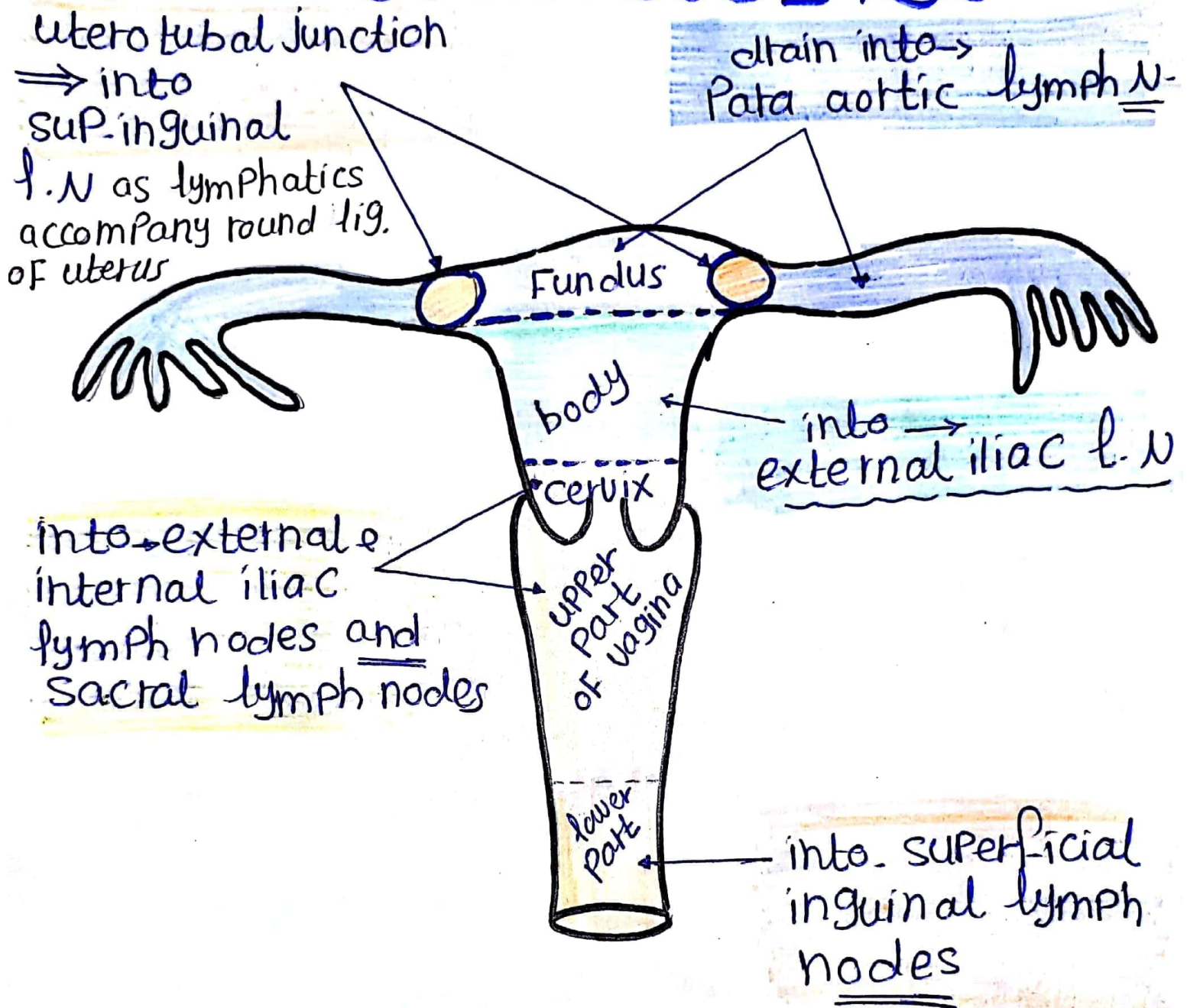

Arterial supply & Lymphatic drainage

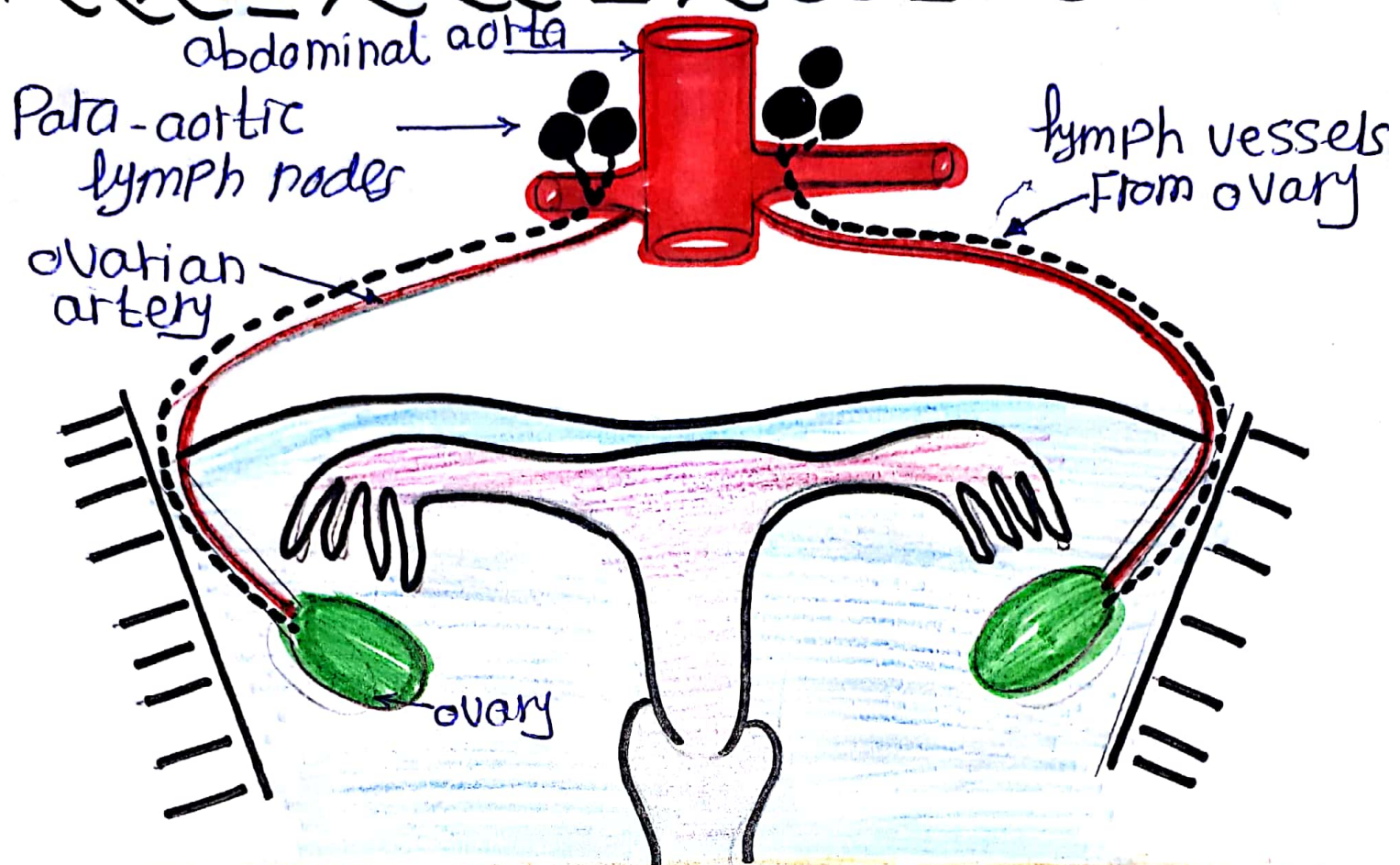

Venous drainage of the ovary



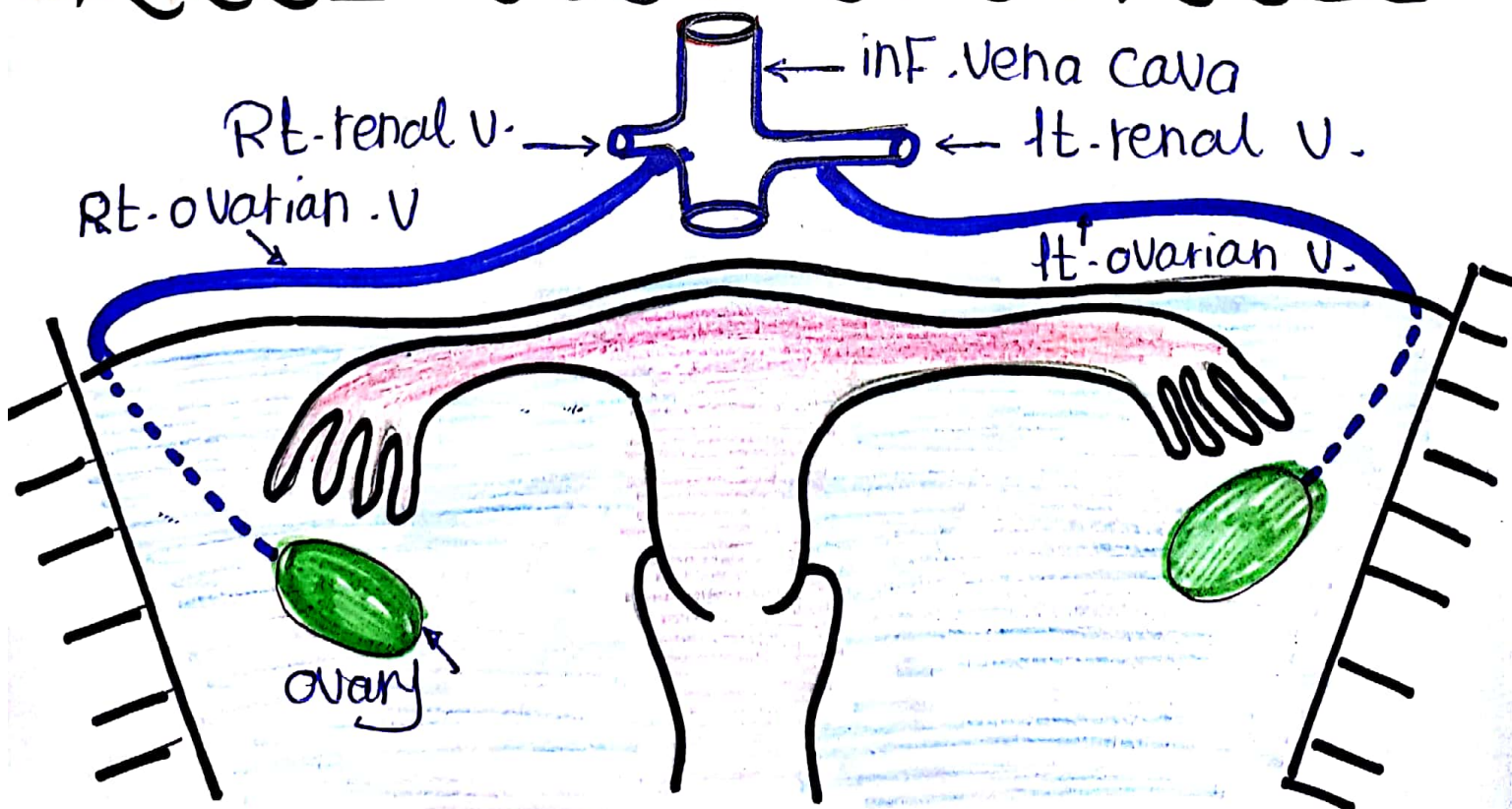

Ligaments attached to Cervix

T.S



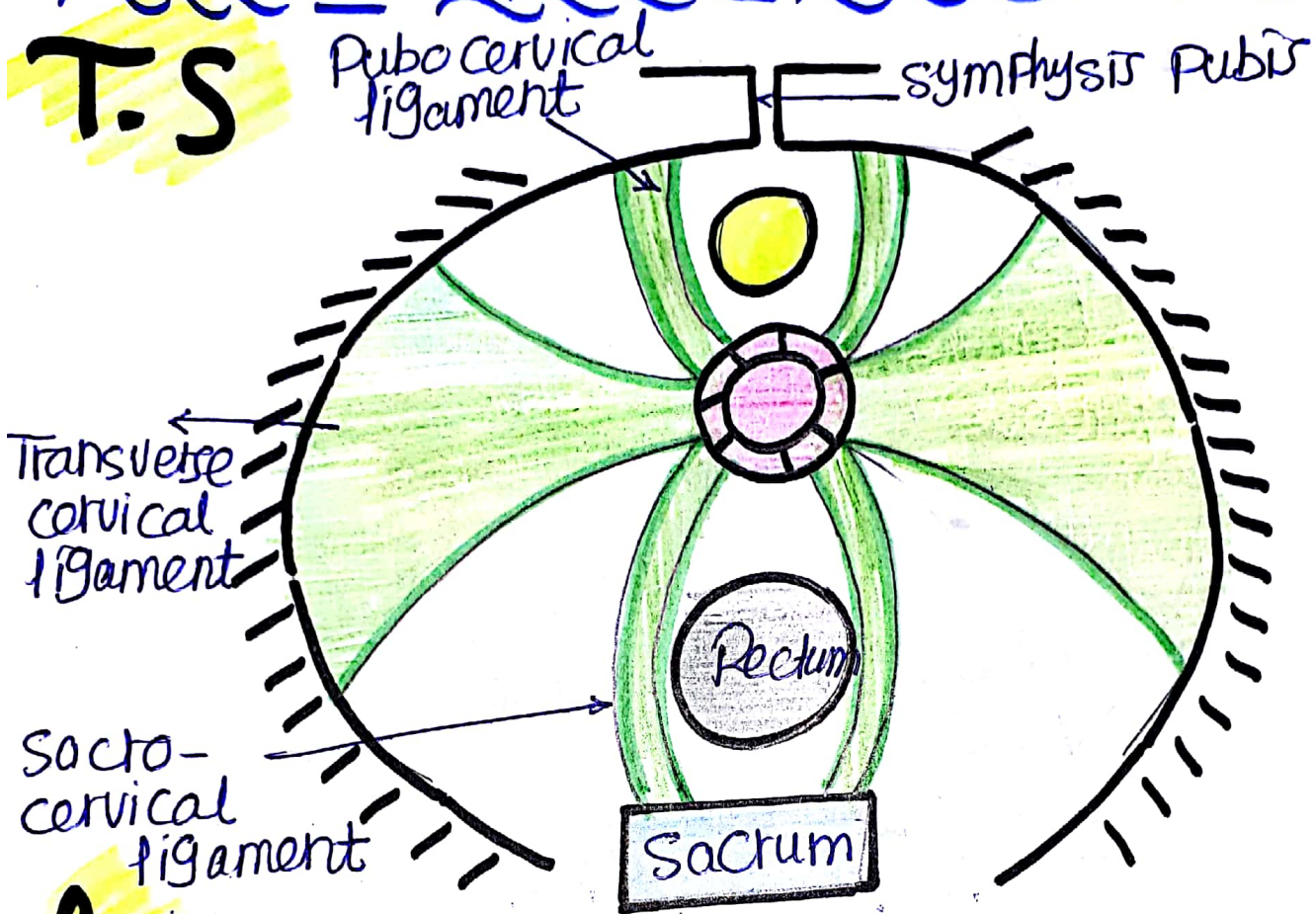

L.S



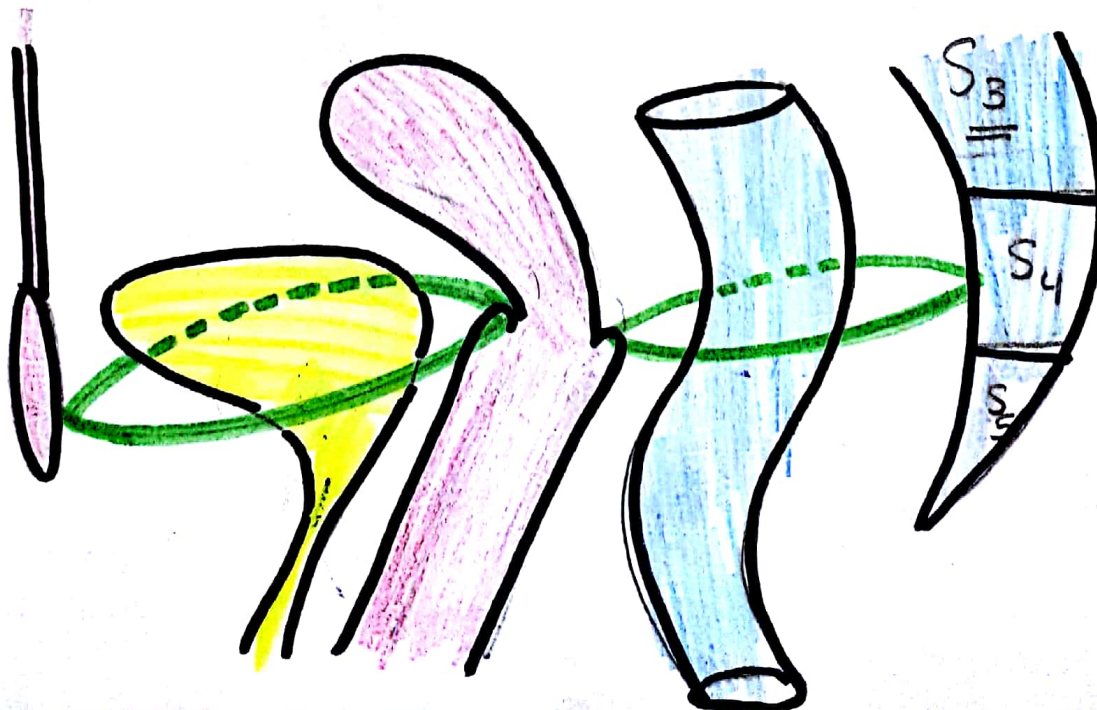

Content of broad ligament



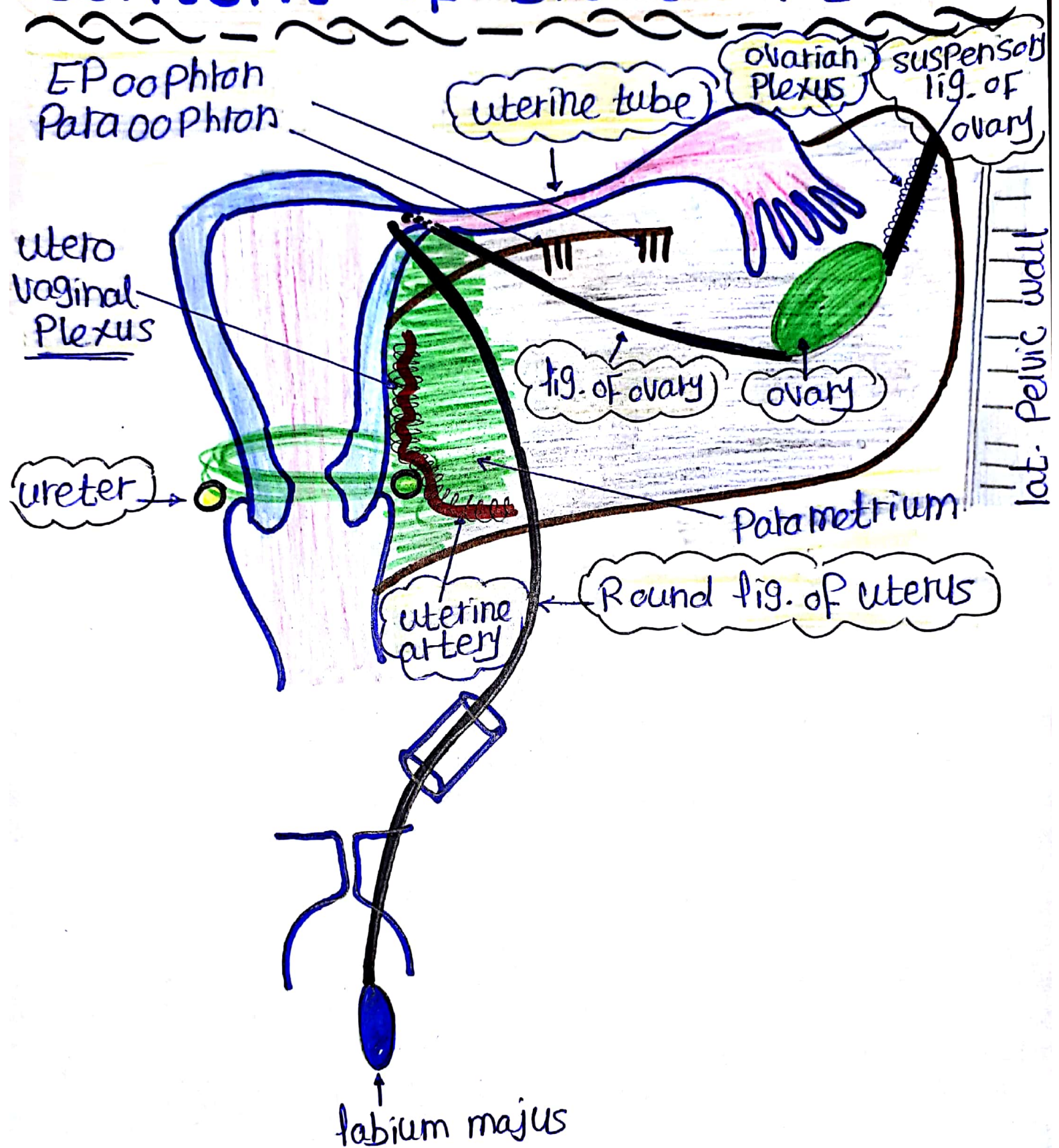

Shape & Borders of broad lig.

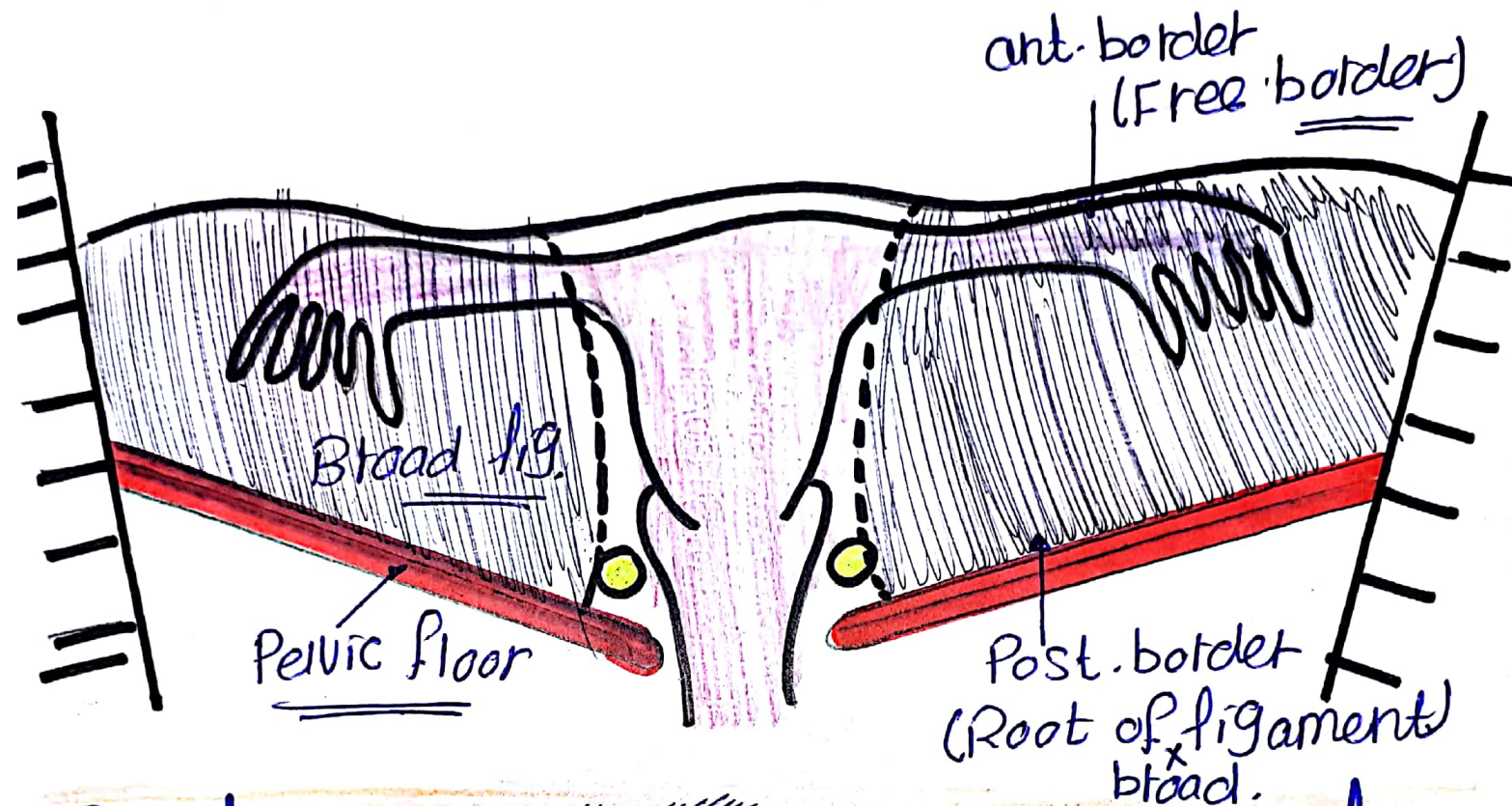

Parts & Content of broad lig.

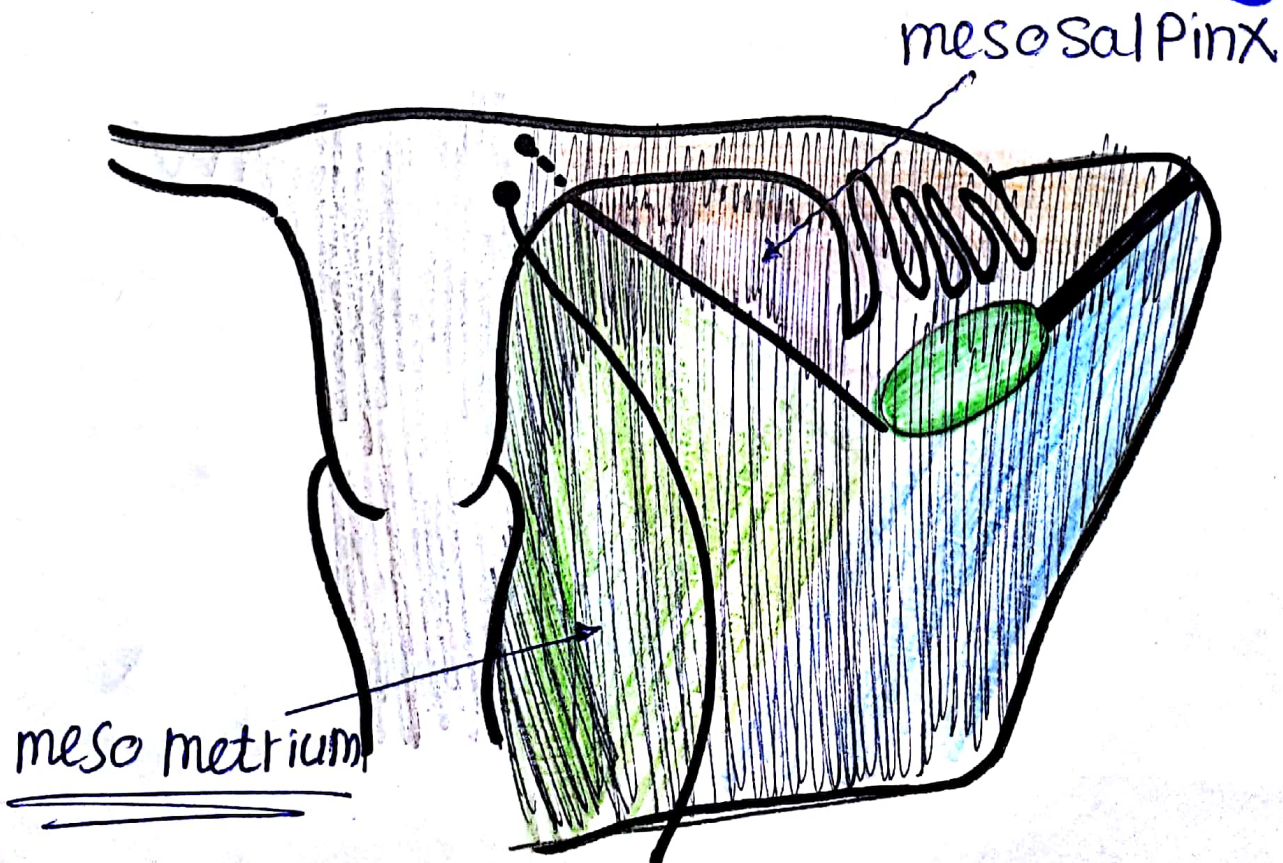

Beginning & end of Rectum and anal Canal

= In front of 3rd
sacral Piece



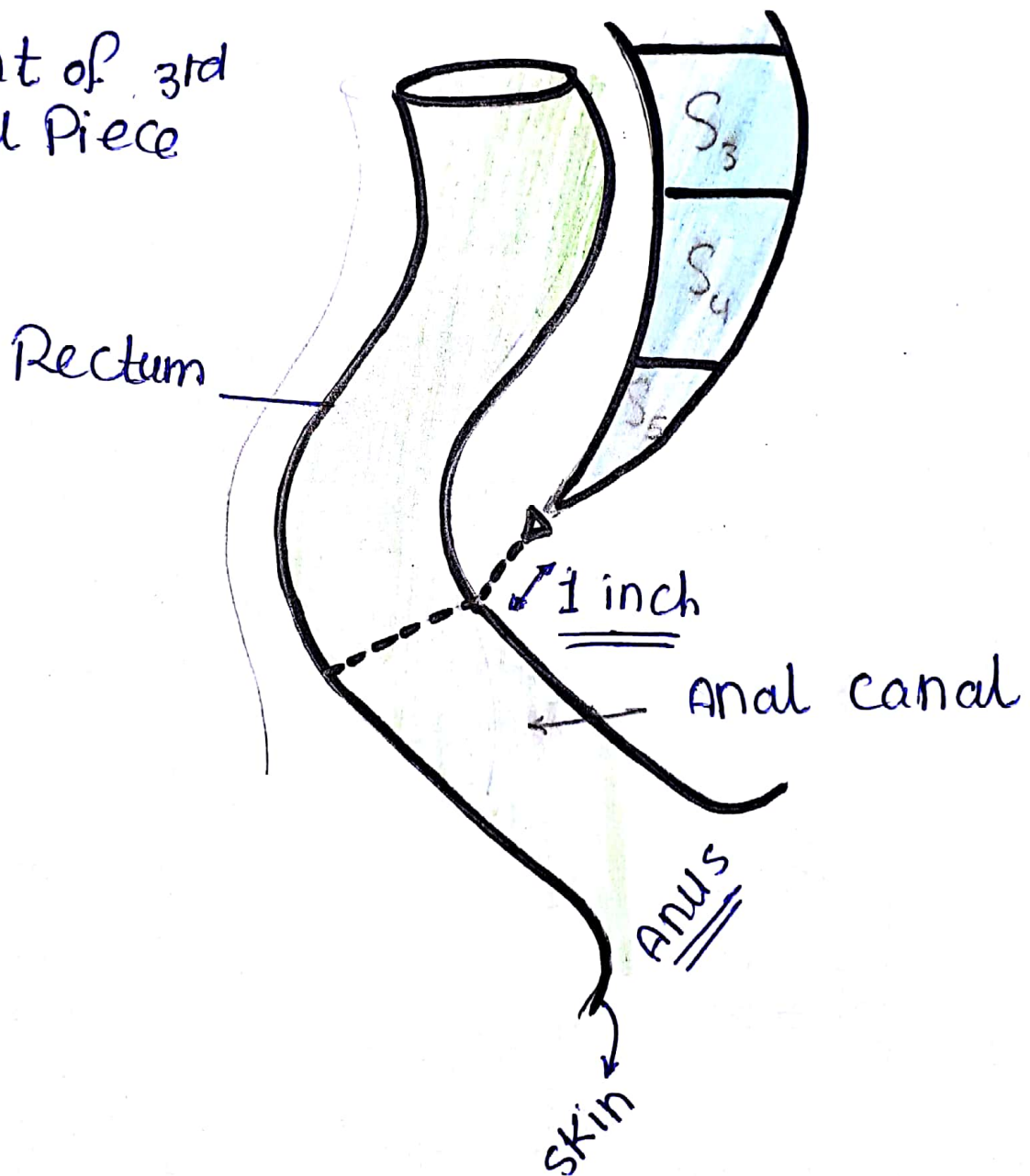

Post. relations of Rectum



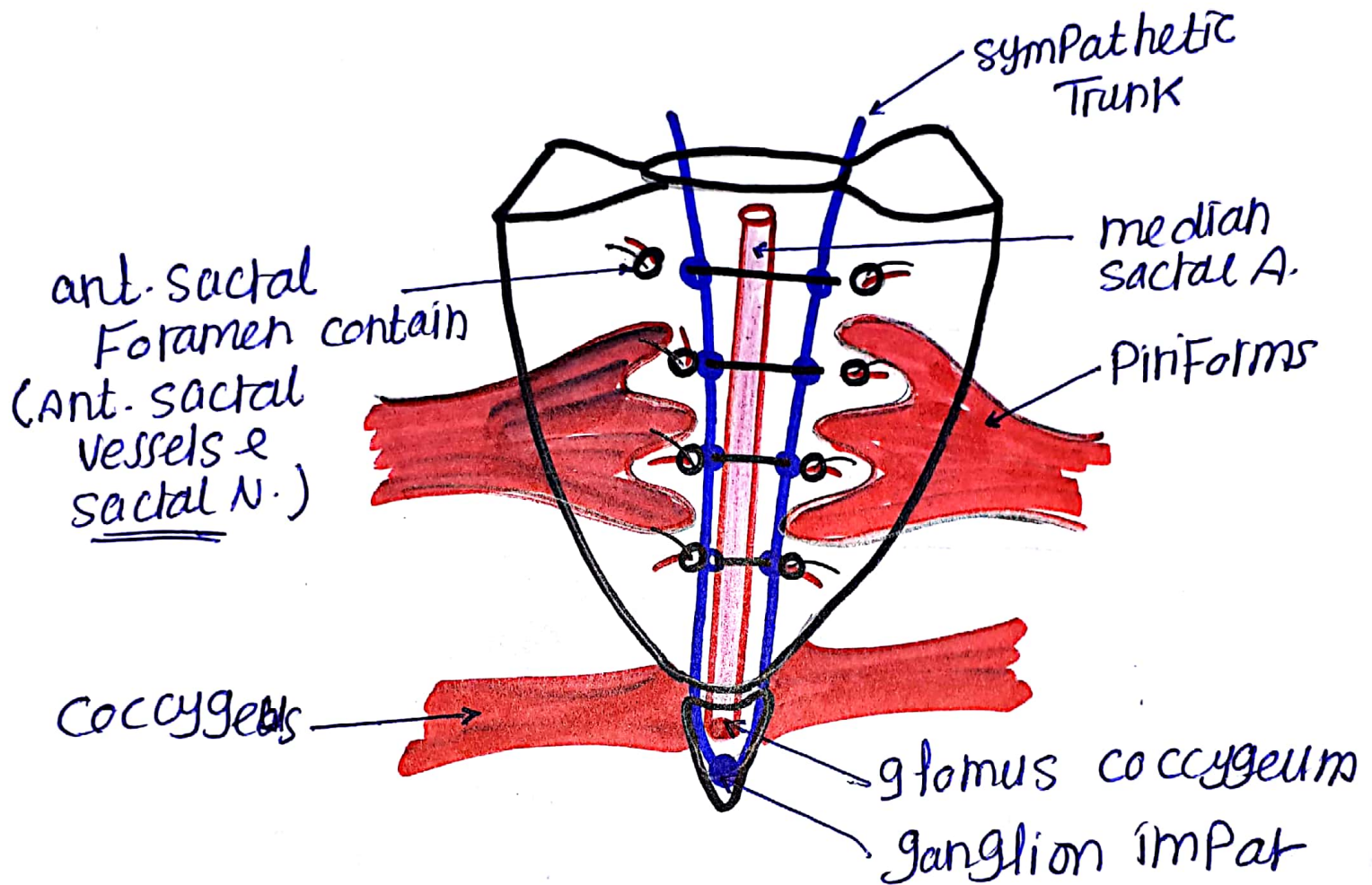

Parts of external anal sphincter



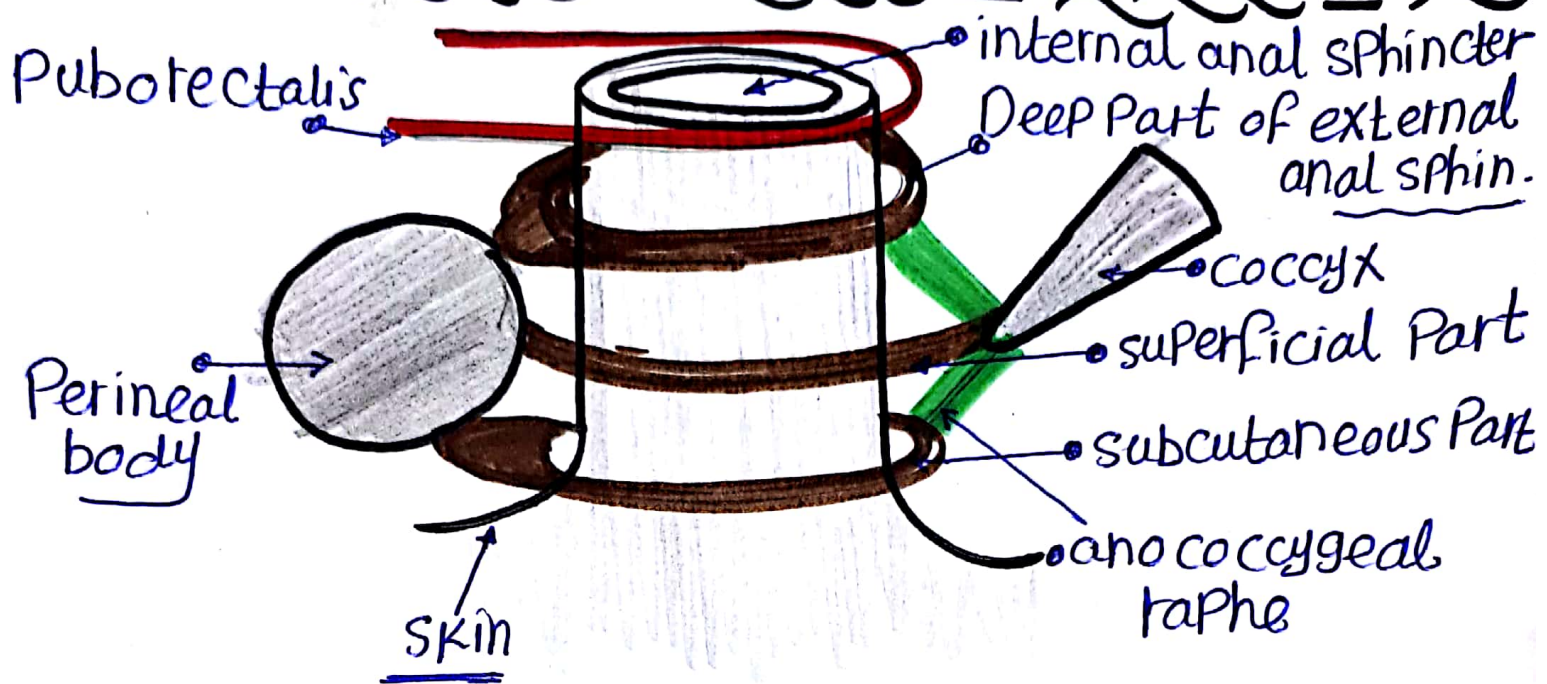

Internal & External anal sphincter

